



PUSHPANJALI HOSPITAL



(A Unit of Pushpanjali Medicare Pvt. Ltd.)

Rajesh Pilot Chowk, Garhi Bolni Road, Rewari-123401 (Haryana), India

Phone No +91-1274-263300, 260021

E-mail : pushpanjalihospitalrewari@gmail.com, CIN: U85110DL1987PTC207727

Lab No:

HISTOPATHOLOGY REQUISITIONFORM

Patient Name Sunder Kumar Referring Doctor Dr. Manoj Yadav Date 20/02/15
 Name _____ Date of Birth 62 Sex: Male / Female OPD
 IPD No _____ Collection Centre _____ Uhid No. 169245

Telephone _____  11934309 RCC _____
 (if different)

Site of Specimen: Antrum

Relevant Clinical History:

Epigastric pain

Additional Clinical and Relevant Data:
(Previous Biopsy/ FNAC/X-ray etc.) Clinical Diagnosis:

Type of Specimen:

Large Medium Small

- Miscellaneous
- IHC markers
- Special Stains
- Microphotography

Antral biopsy to R/O H. Pylori

Histopath Slides / Block for review:

Fixation

Adequate

Inadequate

[Signature]
 Dr. Manoj Yadav
 M.D. (Gastroenterology)
 Reg No. MH 17967
 Pushpanjali Hospital, Rewari

Doctor's Signature's

Patient ID : UHDM169245

Visit Date : 20/02/2025

Patient Name : SURENDER KUMAR

Referred by : Dr. Manoj Yadav

Age/Gender : 62Yrs, Male

Consulted by : Dr Manoj Yadav

UPPER GI ENDOSCOPY Report

Informed consent was obtained from the patient after explaining all the benefits and risks of the procedure which the patient appeared to understand and so stated. The patient was connected to the monitoring devices and placed in left lateral position. The Endoscope (Olympus GIF 7J3) was advanced under direct visualization.



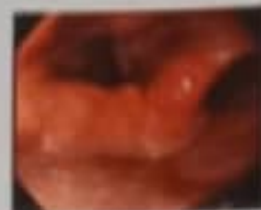

Premedication : Xylocaine spray LA

Esophagus : Glycogenic acanthosis, LA Grade B Esophagitis, Diaphragmatic hiatus at 40 cm, pgf at 39 cm, z line at 39 cm



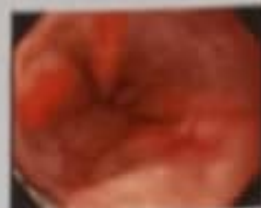

OG Junction : 39 Cm, Hills grade 2

Stomach :

Fundus : Normal

Body : Normal

Antrum : Erosive antral gastritis

Pylorus : Normal



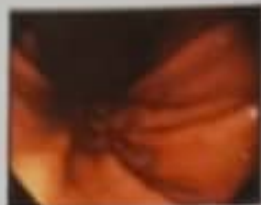

Duodenum :

D1 : Erosions

D2 : Normal



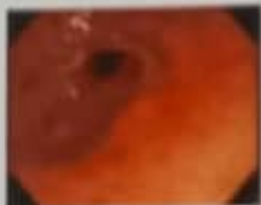

Biopsy : Taken from antrum

Impression : Erosive Esophagogastrroduodenitis, RUT +ve

