



# PUSHPANJALI HOSPITAL



(A Unit of Pushpanjali Medicare Pvt. Ltd.)

Rajesh Pilot Chowk, Garhi Bolni Road, Rewari-123401 (Haryana), India

Phone No +91-1274-263300, 260021

E-mail : pushpanjalihospitalrewari@gmail.com, CIN: U85110DL1987PTC207727

Patient Name : Mr. Waleed UHID No. : 169196 IPD No. : 11604  
 Sex : 39 Yr Bed No. : \_\_\_\_\_ D.O.A. 20-02-25 D.O.S. 20-02-25

## OPERATION THEATRE NOTES

Surgeon In-charge : Dr. Khuram Ash Anesthetist : Dr. Mohit  
 Assistant Surgeon : \_\_\_\_\_ OT Technician : \_\_\_\_\_  
 Staff : Kishor Type of Anaesthesia : L.S.A.  
 Pre-Operative Diagnosis : Malignant tumor RP leg  
 Post-Operative Diagnosis : \_\_\_\_\_  
 Procedure Name : Malignant tumor Excision  
 Operation Started at : 12 PM Operation Finished at : \_\_\_\_\_ Duration : \_\_\_\_\_  
 Sponge Count : \_\_\_\_\_ Whome : \_\_\_\_\_

### Operative Notes :

- Pt kept supine L.S.A
- RP L/A marked painted & draped
- Incision given plane made →  
 Nerve - attached to tumor  
 - Excision done → nerve preserved  
 Closure done as above.

Organ Explained : \_\_\_\_\_  
 Specimen Sent for histopathology (if any) : \_\_\_\_\_  
 Immediate post-operative condition : \_\_\_\_\_

Surgeon's Signature : Khuram Ash  
 Date & Time : 20/2/25 2 PM (am / pm)





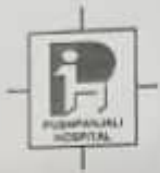

# PUSHPANJALI HOSPITAL

(A Unit of Pushpanjali Medicare Pvt. Ltd.)

Rajesh Pilot Chowk, Garhi Bolni Road, Rewari-123401 (Haryana), India

Phone No +91-1274-263300, 260021

E-mail : pushpanjalihospitalrewari@gmail.com, CIN: U85110DL1987PTC207727



*Dr. Shreyash*

## HISTO PATHOLOGY REQUISITION SLIP

Date *9-2-25*

Name *Mr. Narendra* S/o *Ramchandra*

Age *32 y* Sex *M* Address *Gujra Was*

Admission No.

*UHIJ 169196*  
*11604*

*M.No = 80582-17441*



Specimen Site

Brief Relevant Clinical History

*? Malignant tumor @ R Leg*

Brief Operative Note

*? Newome*

Any Relevant Special Investigation

## CYTOLOGY REQUISITION SLIP

Cytology Papsmear

Clinical Finding and History.....LMP / Any other

Normal / Post Menoposal / Suspicious Lession / Other

Site of Sample

Cervix / Post fomix, Lat Vag wall / endo Cervix

Ref. Dr. *Shreyash*

