

PUSHPANJALI HOSPITAL

(A unit of Pushpanjali Medicare Pvt. Ltd.)

Rajesh Pilot Chowk, Garhi Bolni Road, Rewari - 123 401 (Haryana), India
Phone: +91-1274-260021, 260521, 260500
Email: pushpanjalihospitalrewari@gmail.com

	HISTO PATHOLOGY REQUISIT	TION SLIP
Consultant - Dr. KAN	MAL COLLAND	Data 1512125
Name Mr. RATT	RAM S/o.	RAMDAYAL
Age 73 y 75 Sex Ma UHID - 168852 Gt - A/B Specimen	P. S.	DE NO - 999157697
Brief relevant Clinical History		
Brief Operative Note	Time	dup.
ny Relevant Special Investigatio	n	
	CYTOLOGY REQUISITION S	LIP
tology Papsmear		
nical Finding and History		LMP / /
mal / Post Menoposal / Suspic	ious Lesion / Other	
of Sample rix / Post fornix, Lat Vag wall /	endo Cervix	3
		Ref. Dr

TEST REQUISITION	VEORIVI
	lease refer to the Directory of Services for correct name and specimen type)
LABORATORY Unique	eads refer to the Directory of Sections
atient Details 2	HPESmall
01'0	
	g
ge:	11934341
Sdress:Contact No	
nail ID	6.
	T
erred By:Cantact No	8.
Maternal Screening -Date of Birth:	9.
ight:kg. Height:tinches, LMPiset Unescard Report	Instructions to Laboratory/Clinical Information
ent Name: Pushpayali Rewar	
ent ID:	Information
al Amount	11934341 Ambient Refrigerated F
nount Received: Receipt No.:	1
nount Balance /Due:	Sample / Vial Type Vial ID Barcode
	Contes
yment via: Cash Cheque Credit Platform	
Serum	Total No. of Vials/Container: Specimen Collection Information Date: 16 2 25 Time: 2:0~ Fasting: Yes No Fasting Period: Collection by: Urine Volume: mi Hrs
Consent : I hereby authorize MorQ Laboratory to use and share with affiliates, my personal information inch	authors that ever limited the may conditionable area informations also, as more the test enterior in marketing the
Antermation to the extent applicable by laws and regulations, will be kept confidential and will not be made to at any time in the future. I agree to the access of my medical recents and spectreen for diagnostic and resemen. The sample used for research will be coded to maintain confidentially and will be thecarded as per the confidential. For any less transfer related complaint/query please contact MinO Laboratory for resolution. In a set than MRP of the test requested and the same of the latest requested and the same of the latest relationship in the same of the same of the latest relationship in the latest relationship in the same of the latest relationship in the latest r	publishy available. Further, I authorize the use to be served specialise to read the archive and regulation specified as applicable by law, in the event of may publication by MorQ Laborous of any dispute the jurisdiction will be Head Office. Gurugnum, Haryane. The financial listing arc event is 340 about of the puriod of the server in t

DLQ Laboratory, all associated logos and all associated MOLO Laboratory makes are the trademarks of Molecular Quest Healthcare Pvt. Ltd. Copyright © 2012 r any query reach us at contact@molq.in: Customer cure 9999 776 778; Laboratory 0124-4307906 For more in



PUSHPAN ALI HOSPITAL



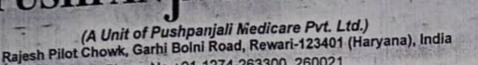

Phone No +91-1274-263300, 260021

E-mail: pushpanjalihospitalrewari@gmail.com; CIN: U85110DL1987PTC207727

A		6	3	B
MA	B	V	Ų,	B [≥]
K	V	NA	вн	1
	Y	CCRE	OUG	-

CALLEGE STREET, STREET		Date	14-02-2025
Ref No.	PDC/USG/OPC/UHID168852	Date	72Y/M
	Mr. Rati Ram	Age & Sex	Name of the last o
Patient's Name		Test Done	USG-
Deferred By	Dr. Kamal	1 CSt DOILE	AND DESCRIPTION OF STREET

ULTRASOUND REPORT OF WHOLE ABDOMEN

- Liver is normal in size and echo-texture. No obvious focal lesion is seen in liver parenchyma. Intra hepatic biliary channels are not dilated. Portal vein is normal. The CBD is not dilated.
- Gall bladder is normally distended. No e/o any obvious calculus or mass lesion is seen.
- Pancreas is normal in size & echotexture with no e/o focal lesion.
- Spleen is normal in size and echotexture. No focal lesion is seen.
- Right Kidney is normal in size, shape & echotexture. Cortico-medullary differentiation is well maintained. No e'o calculus or hydronephrosis is seen on right side.
- A subcentimetric cortical cyst is seen at mid pole of left kidney.
- Left Kidney is normal in size, shape & echotexture. Cortico-medullary differentiation is well maintained. No e/o calculus or hydronephrosis is seen on left side.
- Urinary-bladder is well distended. Mild diffuse irregular urinary bladder wall thickening (5.5mm) with few diverticula is seen likely sequelae to -Chronic urinary bladder outlet obstruction. Few free floating echoes are seen in urinary bladder lumen ?Cystitis. ADV - Urine RME correlation.
- Prostate is enlarged in size volume 31cc.
- -No e/o ascites or free fluid seen. No e/o obvious abdominal lymphadenopathy is seen.

IMPRESSION:

- Bosniak-1 cysts in left kidney.
- Grade I prostatomegaly.
- Mild diffuse irregular urinary bladder wall thickening with few diverticula likely sequelae to -Chronic urinary bladder outlet obstruction.
- ?Cystitis. ADV Urine RME correlation.
- PVRU-356.

Dr. Navdeep MBBS MD (Radiodiagnosis) Consultant Radiologist