



# PUSHPANJALI HOSPITAL



(A Unit of Pushpanjali Medicare Pvt. Ltd.)

Rajesh Pilot Chowk, Garhi Bolni Road, Rewari-123401 (Haryana), India

Phone No +91-1274-263300, 260021

E-mail : pushpanjalihospitalrewari@gmail.com, CIN: U85110DL1987PTC207727

Patient Name : Miss Shela Yadav UHID No. : 164284 IPD No. : 10228  
Age / Sex : 20y / F Bed No. : ..... D.O.A. : 11/01/25 D.O.S. : 11/01/25

## OPERATION THEATRE NOTES

Surgeon In-charge : Dr. Anurag Anesthetist : Dr. Mohan  
Assistant Surgeon : ..... OT Technician : .....  
OT Staff : Kishor Type of Anaesthesia : L.G.A.  
Pre-Operative Diagnosis : Multiple benign lesions @ foot  
Post - Operative Diagnosis : .....  
Procedure Name : Excision of benign tumor + Biopsy  
Operation Started at : ..... Operation Finished at : ..... Duration : .....  
Sponge Count : ..... Whome : .....

### Operative Notes :

- Pt kept supine L.G.A.
- (R) foot scrubbed painted & draped.
- 9 antibiotics
- 4. lesions - removed
- sent for HPE

Organ Explained.....

Specimen Sent for histopathology (if any).....

Immediate post-operative condition.....

Surgeon's Signature..... Anurag

Date & Time..... 11/01/25 (am / pm)









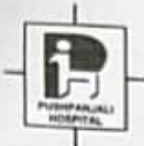

# PUSHPANJALI HOSPITAL



(A Unit of Pushpanjali Medicare Pvt. Ltd.)  
Rajesh Pilot Chowk, Garhi Bolni Road, Rewari-123401 (Haryana), India  
Phone No +91-1274-263300, 260021  
E-mail : pushpanjalihospitalrewari@gmail.com, CIN: U85110DL1987PTC207727

Dr. SHREYASH YADAV

## HISTO PATHOLOGY REQUISITION SLIP

Date 11/01/2025

Name SNEHA YADAV S/o

Age 20y Sex F Address

168284  
10338

Admission No 9996417879

Specimen Site



Brief Relevant Clinical History

? Multiple infected corny

multiple lesion @  
foot

? Benign tumor lesion

Brief Operative Note

? Fungal / Dermatophis

Any Relevant Special Investigation

## CYTOLOGY REQUISITION SLIP

Cytology Papsmear

Clinical Finding and History.....LMP / Any other

Normal / Post Menoposal / Suspicious Lesion / Other

Site of Sample

Cervix / Post fomix, Lat Vag wall / endo Cervix

Ref. Dr. Shreyash Yadav