



PUSHPANJALI HOSPITAL

(A Unit of Pushpanjali Medicare Pvt. Ltd.)

Rajesh Pilot Chowk, Garhi Bolni Road, Rewari-123401 (Haryana), India

Phone No +91-1274-263300, 260021

E-mail : pushpanjalihospitalrewari@gmail.com, CIN: U85110DL1987PTC207727



leeraj

HISTO PATHOLOGY REQUISITION SLIP

Date 13/11

Name Mr. Suraj Kumar S/o. Hansraj

Age 28 Y Sex male Address Mojambahal

Phone Admission No. 8396868

PHID - 158023

PD - 06052



Specimen Site

Ref Relevant Clinical History

Appendix

Ref Operative Note

Relevant Special Investigation

CYTOLOGY REQUISITION SLIP

Cytology Papsmear

Clinical Finding and History

Pre / Post Menopausal / Suspicious Lesion / Other

Site of Sample

Pre / Post fomix, Lat Vag wall / endo Cervix

Ref. Dr.

RITU JAIN

MD (Obst. & Gynae.)
No. HMC - 6712

Agarwal Hospital, New Delhi

K. LAL

ULTRASOUND & IMAGING CLINIC

Patient Name: Mr. Suraj s/o Hans Raj
Age: 28Y/M

Date: 11.09.2024
Ref. By: Dr. Neel Kamal

ULTRASOUND REPORT (WHOLE ABDOMEN)

- Liver:** Normal size, shape & echo pattern.
No evidence of obvious focal mass lesion.
PV - Normal,
CBD - Normal
IHBR - Not dilated.
- GB:** Wall regular & normal thickness.
No evidence of stone / mass seen.
- Spleen:** Normal size, shape & echopattern.
- Pancreas:** Normal size, shape & echo texture.
- Right Kidney:** Normal size, shape & echopattern.
Corticomedullary differentiation normal.
No evidence of nephrolithiasis / nephrocalcinosis.
Pelvicalyceal system normal.
- Left Kidney:** Normal size, shape & echopattern.
Corticomedullary differentiation normal.
No evidence of nephrolithiasis / nephrocalcinosis.
Pelvicalyceal system normal.

No evidence of obvious abdominal lymphadenopathy.
No evidence of free fluid in abdomen.

Urinary Bladder: Normal in wall thickness.
No intraluminal defect noticed.

Prostate: Normal size, shape & echo texture

RIF study: There is e/o blind ending, tubular, non-compressible, non-peristaltic structure seen in right lumbar region s/o inflamed appendix.
Diameter is 10.6mm. Mural wall is thickened. No periappendicular adhesion seen. No periappendicular collection seen.

Imp: Findings s/o acute appendicitis.

ADV: Clinical correlation

DR. RAJESH GOYAL
RADIOLOGIST

21, BRASS MARKET, REWARI-123401 (HARYANA) PH. : 01274-222915, 9992112115



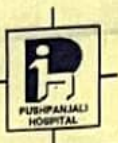

PUSHPANJALI HOSPITAL

(A Unit of Pushpanjali Medicare Pvt. Ltd.)

Rajesh Pilot Chowk, Garhi Bolni Road, Rewari-123401 (Haryana), India

Phone No +91-1274-263300, 260021

E-mail : pushpanjalihospitalrewari@gmail.com, CIN:U85110DL1987PTC207727



Patient Name : Mr. Suraj Kumar UHID No. : 158023 IPD No. : 06052
 Age / Sex : 28 y / m Bed No. : D.O.A. : 12/9/24 D.O.S. : 13/9/24

OPERATION THEATRE NOTES

Surgeon In-charge : Anesthetist :
 Assistant Surgeon : OT Technician :
 OT Staff : Type of Anaesthesia : THS
 Pre-Operative Diagnosis : ACUTE APPENDICITIS
 Post - Operative Diagnosis :
 Procedure Name : LAP APPENDICECTOMY
 Operation Started at : Operation Finished at : Duration :
 Sponge Count : Whome :

Operative Notes :

1. OT Findings - 1. Long and inflamed appendix retrocecal in position
2. Base of the appendix ligated with catgut endoloop
3. Appendix densely adherent to surrounding structures

Organ Exploded :
 Specimen Sent for histopathology (if any) :
 Immediate post-operative condition :

Surgeon's Signature [Signature]

Date & Time : (am / pm)