



# PUSHPANJALI HOSPITAL

(A Unit of Pushpanjali Medicare Pvt. Ltd.)

Rajesh Pilot Chowk, Garhi Bolni Road, Rewari-123401 (Haryana), India

Phone No +91-1274-263300, 260021

E-mail : pushpanjalihospitalrewari@gmail.com, CIN: U85110DL1987PTC207727



## HISTO PATHOLOGY REQUISITION SLIP

Consultant: Dr. JAGMAL SINGH

Date: 13/9/20

Name: Mrs. SHAKUNTALA DEVI W/O MR. RAM

Age: 64y/f Sex: female Address: Vill - KALRAWAS

UID: 106608, IPD: 24-06038 Mobile: 940245

Cat - ECHS Admission No. 2



Specimen: Site:

Brief Relevant Clinical History: Disc L4-L5 space

Brief Operative Note

Any Relevant Special Investigation

## CYTOLOGY REQUISITION SLIP

Cytology Papsmear

Initial Finding and History..... LMI

Normal / Post Menoposal / Suspicious Lesion / Other

Site of Sample

Pre / Post fomix, Lat Vag wall / endo Cervix

Dr. Jagmal Singh  
for





# PUSHPANJALI HOSPITAL



(A Unit of Pushpanjali Medicare Pvt. Ltd.)

Rajesh Pilot Chowk, Garhi Bolni Road, Rewari-123401 (Haryana), India

Phone No +91-1274-263300, 260021

E-mail : pushpanjalihospitalrewari@gmail.com, CIN: U85110DL1987PTC207727

Ref No.	PDC/USG/IPE/UHID106608	Date	12-09-2024
Patient's Name	Mrs. Shakuntla Devi	Age & Sex	64Y/F
Referred By	Dr. Jagmal Singh	Test Done	USG-

## ULTRASOUND REPORT OF WHOLE ABDOMEN

**Liver** is normal in size and echo-texture. No obvious focal lesion is seen in liver parenchyma. Intra hepatic biliary channels are not dilated. **Portal vein** is normal. **The CBD** is not dilated.

**Gall bladder** is partially distended. No e/o any obvious calculus or mass lesion is seen.

**Pancreas** is normal in size & echotexture with no e/o focal lesion.

**Spleen** is normal in size and echotexture. No focal lesion is seen.

**Right Kidney** is normal in size, shape & echotexture. Cortico-medullary differentiation is well maintained. No e/o calculus or hydronephrosis is seen on right side.

**Left Kidney** is normal in size, shape & echotexture. Cortico-medullary differentiation is well maintained. No e/o calculus or hydronephrosis is seen on left side.

**Urinary bladder** is empty.

No e/o ascites seen.


No e/o obvious abdominal lymphadenopathy is seen.

No USG e/o appendicitis is seen.

### IMPRESSION :

- No significant abnormality detected.

**Adv:** clinical correlation.

  
**Dr. Ritesh Garg**  
MBBS MD (Radiodiagnosis)  
Consultant Radiologist





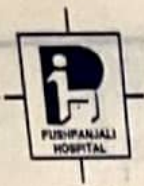

# PUSHPANJALI HOSPITAL



(A Unit of Pushpanjali Medicare Pvt. Ltd.)

Rajesh Pilot Chowk, Garhi Bolni Road, Rewari-123401 (Haryana), India

Phone No +91-1274-263300, 260021

E-mail : pushpanjallhospitalrewari@gmail.com, CIN: U85110DL1987PTC207727

Patient Name : Mrs. SHAKUNTALA DEVI UHID No. : 106608 IPD No. : 06038

Age / Sex : 64 y/f Bed No. : D.O.A. 12/09/24 D.O.S. 13/09/24

## OPERATION THEATRE NOTES

Surgeon In-charge : Dr. Jyot Singh Anesthetist : Dr. MOHI T. ARORA

Assistant Surgeon : OT Technician : RAJ KISHOR, DEVENDEK PRASATI

OT Staff : S. B. RAWAT, NITESH Type of Anaesthesia : G/A

Pre-Operative Diagnosis :

Post - Operative Diagnosis :

Procedure Name : LEMIPAC TO MY L4-L5 Discectomy

Operation Started at : 12:40 pm Operation Finished at : 2 pm Duration : 1:20 Hour

Sponge Count : Whome :

### Operative Notes :

lambring to and L5 discectomy  
1 Central disc prolapse at L5  
Lumbar D. disc prolapse of L5



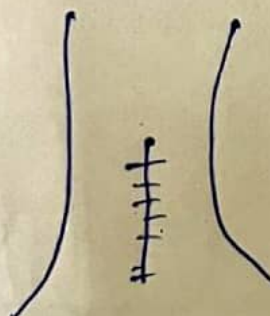

Dome positive

↓  
disc prolapse

Spinal Disc Protrusion

Spinal nerves exiting the disc &  
relieved by C-arm. The L5 disc prolapse  
medial, small tear of annulus  
disc removed, disc was adherent  
to the posteriorly, done &  
paper holder

Organ Exploded :

Specimen Sent for histopathology (if any) :

Immediate post-operative condition :

Surgeon's Signature : Jyot Singh

Date & Time : (am / pm)