



PUSHPANJALI HOSPITAL



(A Unit of Pushpanjali Medicare Pvt. Ltd.)
Rajesh Pilot Chowk, Garhi Bolni Road, Rewari-123401 (Haryana), India
Phone No +91-1274-263300, 260021
E-mail : pushpanjalihospitalrewari@gmail.com, CIN: U85110DL1987PTC207727

Patient Name : Teenu Chauhan UHID No. : 104664 IPD No. : 5927
Age / Sex : 25 Y / F Bed No. : D.O.A. 10/9/24 D.O.S. 10/9/24

OPERATION THEATRE NOTES

Surgeon In-charge : Dr. Kuan Yoda Anesthetist : Dr. Mohit
Assistant Surgeon : OT Technician :
OT Staff : Type of Anaesthesia : SA

Pre-Operative Diagnosis :
Post - Operative Diagnosis : Prv USSG showed ST Gblly 266w

Procedure Name : em USS SA w B/c tubectomy

Operation Started at : Operation Finished at : Duration :
Sponge Count : Whome :

Operative Notes :

pt. laid supine ISA. Ports cleared & draped. SAC put in. Pfannenstiel incision taken. VV fold opened. Bladder retracted. Keher incision taken. Prv scar thinned out. Excess Bary delivered as VX CTAD. Cord doubly clamped, cut. Bary headed over. Bladder delivered complete. w/ ut sutured. w/ may not cont. tubectomy done. Counts complete. Hemostasis complete. Abdominal closed in layers skin sutured. w/ may not cont. tubectomy done. ASD done BPr done

Organ Exploded : ASD done BPr done

Specimen Sent for histopathology (if any) : ASD done BPr done

Immediate post-operative condition :

Surgeon's Signature : [Signature]

Date & Time : (am/pm)



PUSHPANJALI HOSPITAL



(A Unit of Pushpanjali Medicare Pvt. Ltd.)

Rajesh Pilot Chowk, Garhi Bolni Road, Rewari-123401 (Haryana), India

Phone No +91-1274-263300, 260021

E-mail : pushpanjalihospitalrewari@gmail.com, CIN: U85110DL1987PTC207727

Ref No.	PDC/USG/OPC/UHID104664	Date	22-08-2024
Patient's Name	Mrs. Teenu Chaudhary w.o Mohit Kumar	Age & Sex	24Y/F
Referred By	Dr. Kiran Yadav	Test Done	USG-

OBSTETRICS SCAN

LMP: 04-01-2024 (Gestational age by L.M.P. 33wks 0day)

Scan shows single foetus with **cephalic** presentation.

Foetal cardiac activity and foetal movements are seen. FHR: 130BPM.

No obvious gross congenital anomaly (brain, spine & abdomen) is seen at present in present fetal position.

Amniotic fluid is excess (AFI=20cm).

Parameter	Measurement	Gest Age	
BPD	: 8.58cm	34weeks	4days
Head Circumference	: 31.02cm	34weeks	5day
Abd Circumference	: 29.27cm	33weeks	2days
Femur length	: 6.22cm	32weeks	2day

Foetal wt is :2147 + 322gms.

Computed mean gestational age is 33weeks 5days.

EDD by USG is : 05/10/2024

Placenta is posteriorly located and is in upper segment. Placental maturity is grade 'I'.

No loop of cord seen in fetal neck region.

IMPRESSION : Single live intrauterine pregnancy of 33Weeks 5days \pm 1 week with polyhydrominos. BPS 10/10

I, Dr. Ritesh Garg, declare that while conducting ultrasonography on this patient, I have neither detected nor disclosed the sex of her fetus to anybody in any manner.

Dr. Ritesh Garg
MBBS MD (Radiodiagnosis)
Consultant Radiologist

गर्भवती महिला की घोषणा
मैं श्रीमती Teenu Chaudhary w.o Mohit Kumar घोषणा करती हूँ की मैंने अल्ट्रासोनोग्राफी/छाया चित्रण आदि करवाकर अपने भ्रूण के लिंग की जाँच नहीं करवाई है। भ्रूण लिंग के विषय में हमारी डॉक्टर से कोई बातचीत नहीं हुई है

Teenu
गर्भवती महिला के हस्ताक्षर/ अंगूठा



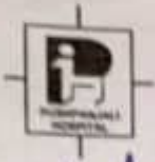

PUSHPANJALI HOSPITAL



(A Unit of Pushpanjali Medicare Pvt. Ltd.)

Rajesh Pilot Chowk, Garhi Bolni Road, Rewari-123401 (Haryana), India

Phone No +91-1274-263300, 260021

E-mail : pushpanjalihospitalrewari@gmail.com, CIN: U85110DL1987PTC207727

HISTO PATHOLOGY REQUISITION SLIP

Date 10/9/24

Name Mrs Teenu Chaudhary w/o Mohit kumar

Age 25Y Sex female Address Barlauda

Phone 8684843614
Admission No. 8684843614

UHID- 104664

IPD- 05927



Specimen..... Site.....

Brief Relevant Clinical History

① Rt tubectomy specimen

Brief Operative Note

② Left tubectomy specimen



Any Relevant Special Investigation

CYTOLOGY REQUISITION SLIP

Cytology Papsmear

Clinical Finding and History.....LMP / Any other

Normal / Post Menoposal / Suspicious Lesion / Other

Site of Sample

Cervix / Post fomix, Lat Vag wall / endo Cervix

Ref. Dr.....