



PUSHPANJALI HOSPITAL



(A Unit of Pushpanjali Medicare Pvt. Ltd.)

Rajesh Pilot Chowk, Garhi Bolni Road, Rewari-123401 (Haryana), India

Phone No +91-1274-263300, 260021

E-mail : pushpanjalihospitalrewari@gmail.com, CIN: U85110DL1987PTC207727

Dr Komal

HISTO PATHOLOGY REQUISITION SLIP

Date..... 18/7/24

Name..... Sumet Singh..... S/o.....

Age..... 78.7..... Sex..... M..... Address.....

153674
3871

Admission No. 9467836525

Specimen.....  11056845..... Site.....

Brief Relevant Clinical History
TURP chips

Brief Operative Note

Any Relevant Special Investigation

CYTOLOGY REQUISITION SLIP

Cytology Papsmear

Clinical Finding and History..... LMP / Any

Normal / Post Menoposal / Suspicious Lesion / Other

Site of Sample

Exocervix / Post fornix, Lat Vag wall / endo Cervix

Ref. Dr.....



TEST REQUISITION FORM

Unique Identifier

Test Name/Test Code

(Please refer to the Directory of Services for correct name and code)

1 HPE Small



Patient Details

First Name: Sumer Singh Last Name: 153674

Age: 78/M Gender: Male Female

Address: _____

Contact No: _____

Mobile ID: _____

Referred By: _____ Contact No: _____

Maternal Screening -Date of Birth- [][][][][][]

Weight: _____ kg Height: _____ ft _____ Inches LMP: _____ Let Us Assist Report

Referring Information

Referring Name: Pushpanjali Rawar

Referring ID: _____

Referring Amount: _____

Referring Receipt Received: _____ Receipt No.: _____

Referring Balance /Due: _____

Referring Payment via: Cash Cheque Credit ePlatform

Instructions to Laboratory/Clinical Information

Temperature: Ambient Refrigerated

Sample / Vial Type

Conten

Vial ID Barcode

Specimen Type Received (For MolQ use only)

- Serum
- Plasma EDTA/FL/CIT
- SST
- W Blood EDTA
- W Blood Fluoride
- W Blood Heparin
- W Blood Sodium Citrate
- Semen
- Bone Marrow
- FN Aspirate
- Tissue Formalin
- Paraffin Block
- Smear
- Slide (H&E)
- Pus
- Blood Culture Bottle
- CSF
- Fluid
- BAL
- Sputum
- Urine
- Stool
- Swab
- Others

Referring Sample Type/Source: _____

Received Specimen Information (For MolQ use only)

Temperature: Ambient Refrigerated Frozen

Time: _____

ID: _____ No. of Vials/container: _____

1 _____ 2 _____

Signature of Accessioning Officer(s)

Total No. of Vials/Container: _____

Specimen Collection Information

Date: 18/7/24 Time: 9:00

Fasting: Yes No Fasting Period: _____

Collection by: _____

Urine Volume: _____ ml Hrs. _____

I, the undersigned, authorize MolQ Laboratory to use and share with affiliates, my personal information including but not limited to my condition/disease information etc. as may be necessary to perform the test to the extent applicable by law and regulations. I agree to the access of my medical records and specimen for diagnostic and research purposes. For any test/service related complaint/query please contact MolQ Laboratory. For resolution in case of any dispute the jurisdiction will be Head Office, Gurugram, Haryana. The financial liability is of the patient.

Date: _____ Patient: _____



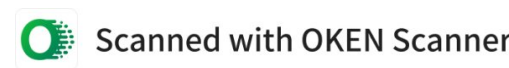

PUSHPANJALI HOSPITAL

(A Unit of Pushpanjali Medicare Pvt. Ltd.)

Rajesh Pilot Chowk, Garhi Bolni Road, Rewari-123401 (Haryana), India

Phone No +91-1274-263300, 260021

E-mail : pushpanjalihospitalrewari@gmail.com, CIN: U85110DL1987PTC207727



Ref No.	PDC/USG/OPC/UHID153674	Date	17-07-2024
Patient's Name	Mr. Sumer Singh	Age & Sex	70Y/M
Referred By	Dr. Kamal	Test Done	USG-

ULTRASOUND REPORT OF WHOLE ABDOMEN

Liver is normal in size and echo-texture. No obvious focal lesion is seen in liver parenchyma. Intra hepatic biliary channels are not dilated. **Portal vein** is normal. **The CBD** is not dilated.

Gall bladder is partially distended. No e/o any obvious calculus or mass lesion is seen.

Pancreas is normal in size & echotexture with no e/o focal lesion.

Spleen is mildly enlarged in size (12.5cms) and normal in echotexture. No focal lesion is seen.

Right Kidney is normal in size, shape & echotexture. Cortico-medullary differentiation is well maintained. No e/o calculus or hydronephrosis is seen on right side.

Left Kidney is normal in size, shape & echotexture. Cortico-medullary differentiation is well maintained. No e/o calculus or hydronephrosis is seen on left side.

Urinary bladder is well distended. UB wall is diffusely thickened, measures about 5.5mm.

Prostate is mildly enlarged in size volume 32cc.

No e/o ascites or free fluid seen.

No e/o obvious abdominal lymphadenopathy is seen.

No USG e/o appendicitis is seen.

IMPRESSION :

- > Mild splenomegaly.
- > Mild prostatomegaly with cystitis. PVR:- 12cc.

Adv: clinical correlation.

Dr. Ritesh Garg
MBBS MD (Radiodiagnosis)
Consultant Radiologist



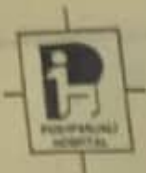

PUSHPANJALI HOSPITAL

(A Unit of Pushpanjali Medicare Pvt. Ltd.)

Rajesh Pilot Chowk, Garhi Bolni Road, Rewari-123401 (Haryana), India

Phone No +91-1274-263300, 260021

E-mail : pushpanjalihospitalrewari@gmail.com, CIN: U85110DL1987PTC207727



Name : Mr. Sumen Singh UHID No. : 153677 IPD No. : 24-03871

Sex : 76 Y/M Bed No. : D.O.A. 17/07/24 D.O.S. 18/07/24

OPERATION THEATRE NOTES

Surgeon In-charge : Dr. Kamal Anesthetist : Dr. Mohit

Assistant Surgeon : Dr. Yogesh OT Technician :

OT Staff : Type of Anaesthesia : SA

Pre-Operative Diagnosis : BPE

Post - Operative Diagnosis :

Procedure Name : TURP + OIU

Operation Started at : Operation Finished at : Duration :

Sponge Count : Whome :

Operative Notes : findings : Grade II Obstructive Prostatomegaly
High bladder Neck
Proximal bulbar Urethral stricture

Procedure : After P & S of Parts, TASP, Cystoscopy done, above mentioned findings are noted, OIU done at 12'o clock position. Resection of prostate done i Bipolar resectoscope. Chips retrieved using Hilt's evacuator. Complete Hemostasis ensured. 20Fr 3 way Foley's Catheterization done & NS Irrigation started.

Organ Explained :

Specimen Sent for histopathology (if any) : TURP chips

Immediate post-operative condition : Good

Surgeon's Signature : [Signature]

Date & Time : 18/7/24 (am / pm)