



# PUSHPANJALI HOSPITAL

(A unit of Pushpanjali Medicare Pvt. Ltd.)

Rajesh Pilot Chowk, Garhi Boini Road, Rewari - 123 401 (Haryana), India

Phone: +91-1274-260021, 260521, 260500

Email: pushpanjalihospitalrewari@gmail.com

CIN : U85110DL1987PTC207727

## HISTO PATHOLOGY REQUISITION SLIP



Date... 13/7/24

Name: Anshu S/o

Age: 43 y Sex: F Address:

UHD-153271 Admission No. 86073652

-3726 (L) Breast Tissue with Site

Relevant Clinical History: Tumor

Operative Note: Large (L) Breast Phyllodes Tumor

Relevant Special Investigation: (L) Breast Phyllodes Tumor

## CYTOLOGY REQUISITION SLIP

gyp Papsmear  
Clinical Finding and History..... LMP / Any c

al / Post Menoposal / Suspicious Lesion / Other

f Sample  
t / Post fornix, Lat Vag wall / endo Cervix

Ref. Dr.



# PUSHPANJALI HOSPITAL



(A Unit of Pushpanjali Medicare Pvt. Ltd.)

Rajesh Pilot Chowk, Garhi Bolni Road, Rewari-123401 (Haryana), India

Phone No +91-1274-263300, 260021

E-mail : pushpanjalihospitalrewari@gmail.com, CIN: U85110DL1987PTC207727

Ref No.	PDC/USG/OPC/UHD153277	Date	03-07-2024
Patient's Name	Mrs. Indra	Age & Sex	43Y/F
Referred By	Dr. Neeraj	Test Done	USG-

## ULTRASOUND REPORT OF LEFT BREAST

*Left breast is examined using a linear probe.*

An ill-defined hypoechoic lesion of size 91x44mm is seen in retroareolar region of left breast, showing flow on color doppler-? Fibroadenoma/ Phyllodes tumor.

Nipple areolar complex appears normal.

The axillary tails are unremarkable.

No obvious lymphnode is noted in left axilla.

**Adv:- Mammography, FNAC and Please correlate clinically.**

**Dr. Ritesh Garg**  
MBBS MD (Radiodiagnosis)  
Consultant Radiologist



No. 03726  
27



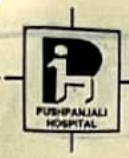

# PUSHPANJALI HOSPITAL



(A Unit of Pushpanjali Medicare Pvt. Ltd.)  
Rajesh Pilot Chowk, Garhi Bolni Road, Rewari-123401 (Haryana), India  
Phone No +91-1274-263300, 260021  
E-mail : pushpanjalihospitalrewari@gmail.com, CIN: U85110DL1987PTC207727

Patient Name : Mrs. INDRA UHID No. : 153277 IPD No. : 24-03726  
Age / Sex : 43y / F Bed No. : D.O.A. : 13/7/24 D.O.S. : 13/7/24

## OPERATION THEATRE NOTES

Surgeon In-charge : Anesthetist :  
Assistant Surgeon : OT Technician :  
OT Staff :  
Pre-Operative Diagnosis : LARGE (L) BREAST PHYLLODES TUMOR  
Post - Operative Diagnosis :  
Procedure Name : (L) SIMPLE MASTECTOMY DONE (Nipple preserved)  
Operation Started at : Operation Finished at : Duration :  
Sponge Count : Whome :

### Operative Notes :

OT Findings -

1. Large (L) Breast  
? Phyllodes tumor completely occupying (L) Breast of approx 9 x 6cm in size
2. Nipple and areola complex preserved

Organ Explained :  
Specimen Sent for histopathology (if any) :  
Immediate post-operative condition :

Surgeon's Signature :  
Date & Time : (am / pm)