MRI RIGHT WRIST

The axial and coronal planes using a plane of the axial and coronal planes using a plane.

INDINGS

Small multiloculated ganglion cyst measuring approx. 12.7 x 7.2 x 5.0mm seen on dorsal aspect of scapho-luno-capitate intercornal intercor scapho-luno-capitate intercarpal joints without any tenosynovitis or marrow edema at present scan.

The two rows of carpal boards The two rows of carpel bones are normal with normal carpel arches. The marrow signals from the carpel bones, lower ends of radius at large large

bones, lower ends of radius and ulna and bases of metacarpal bones are normal.

- Inter-carpal, carpo-meta-carpal and joints between the radio-ulna and carpel bones are normal. The articular surfaces are normal. No obvious erosion is seen. Triangular fibro-cartilage complex is normal in signals and march ale in signals and morphology.
- The extensor retinaculum and the extensor tendons are normal in signal and morphology.
- The flexor retinaculum and the flexor tendons are normal in signals and morphology
- The intrinsic ligaments of the wrist on the dorsal and volar aspects are normal.
- Median and ulnar nerves are normal in signals and morphology.
- Vessels around the wrist joints are normal.
- Skin and muscles around the wrist joints are normal.

Small multiloculated ganglion cyst measuring approx. 12.7 x 7.2 x 5.0mm seen on dorsal aspect scapho-luno-capitate intercarpal joints without any tenosynovitis or marrow edema at present scape IMPRESSION:

Please corr late clinically



DR. ANH KUMAR VERMA MRRS, MIDERADIO-DIAGNOSIS) CONSILIANT RADIOLOGIST





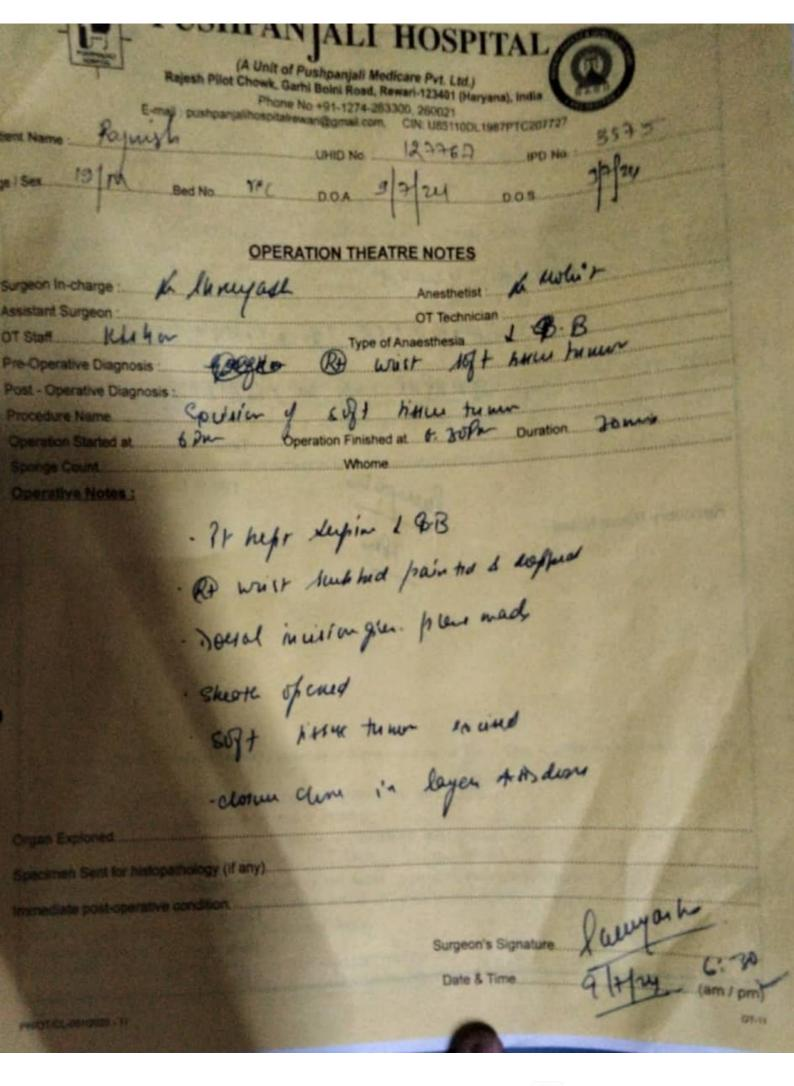

PUSHPANJALI HOSPITAL

(A Unit of Pushpanjali Medicare Pvt. Ltd.) Rajesh Pilot Chowk, Garhi Bolni Road, Rewari-123401 (Haryana), India

Phone No +91-1274-263300, 260021

E-mail : pushpanjalihospitalrewari@gmail.com, CIN: U85110DL1987PTC207727

ш	-	400			
ŁЪ	25.	RE.	10	91	-
e	e (c)	1000	œ	Α.	м

HISTO PATHOLOGY REQUISITION SLIP

, INCIOTATION OF THE MARKET	09/07/24
Mr Rainish yadar so Ra	Jale
194 Sex M Address Chanda	ual
10b = 9602081504 Ad	mission No. UHID = 127767
ne Ma Rajnish ya dav sio Roman May sex Manda Address Chanda Address Chanda Address Chanda Address Chanda Address Chanda	170 = 35 +3
simenSite	
Relevant Clinical History	
ACCESSOR STATE OF THE STATE OF	
Genglian Re wwist	
Operative Note	
elevant Special Investigation	
CYTOLOGY REQUISITION	SLIP
gy Papsmear	
Il Finding and History	LMP / Any other
I / Post Menoposal / Suspicious Lession / Other	
Sample	a your
/ Post fomix, Lat Vag wall / endo Cervix	Ref. Dr. Junyan
	Noi. Di-f

	TEST REQUISITION FORM					
			Test Name/Test Code			
BORATORY	Unique Identifier		(Please refer to the Directory of Services for con			
t Details	DESCRIPTION OF THE PARTY OF THE		11000 0 11			
me: Rainist	dadavLast Nam	e: 127767	2 HPE Small			
ialm	Gender: Male	Female	3 3 11856946			
2			4 = 11856946			
	Contact No.		5			
D:			6.			
i by:	Contact No		7.			
ernal Screening-Date	of Birth: D D M	M VVVV	1 8.			
kg. Height		Last Ultrasport Popini				
nformation			Instructions to Laboratory/Clinic			
me: Pushpar	njali Rewo	nl				
ount:						
	Receipt No.		S formation			
alance/ Due:			T 11856946 ent Refrig			
via:			Sample / Vial Type			
1057	e Credit	ePlatform	Conten			
	(For MolQ use only		Corger			
III Type Received	I'l Roop Marrow	TI CSE				
a: EDTA/FL/CIT	☐ FN Aspirate ☐ Tissue Formalin	☐ Fluid ☐ BAL				
od EDTA	☐ Paraffin Block	☐ Sputum				
od Fluoride	☐ Smear	☐ Unne				
od Heparin	☐ Slide (H & E)	☐ Stool				
od Sodium Citrate	☐ Pus	☐ Swab				
	☐ Blood Culture Bottle	☐ Others				
mple Type/ Source						
Specimen inform	nation (For MolQ u	se only)				
ture: Ambient	Refrigerated	Frozen	Total No. of Vials/Container:			
):	No. of vials/col	ntainer	Date: 10 7 24 Time:			
1	2		Fasting: Yes \(\text{No } \text{ Fasting} \) Collection by: Surender Kun			
	cessioning Officer(s)		Urine Volume			
earch purpose, samples used for research will	immediate research and in future be coded to maintain confider	re research of any kind an initiality and will be diseas	formation including but not limited to any condition and regulations, will be kept confidential and will not all any time in the future. I agree to the access of a reded as per the rules and regulations specified as apply dispute the jurisdiction will be Head Office. Gargae			
ary and is not more than MRP मू प्रधानशास को अधिकृत करता है कि है हिंग जनकारों को सका उन्हें गीक रूप से कि जो नमूक जार के किए उपकटप के प्रधान और किसों को प्रकार के अनुसारक	of the lest requested. मेरी वर्ज व्यक्तिमत जनकारी अपनी किसी ह हान की जाए, जो कि कानूनी सीमा के अट राज्या था, उसमें से बच्चे हर समूने का प्रयो के जिए उपयोग में दिया जो सामान है।	में ताजा के साथ सड़ता कर सकती. रेत हो। मेरी इस जरूप की जानका गाउना कभी में, किसी भी समय	के मेरे वैज्ञारी की हासत या सुपना कर खुलाता अगर क्रीक्षण के सचा री को पूर्ण कर में पून रक्त आएं और साम्यानिक स्था के उपलब्ध क क और किसी को पुरुष्ट के प्रयोग के लिए उपयोग के ना सकते हैं। मैं सह			
ते पूर्व रूप से अधित क्षिण जा और स्व में तिथे की जिसे जास्त्रीयों को पूर्व दे	त कर में रहत आएटा, उन्हें इसको नष्ट किय कर में गुरू रक्षा उन्होंका	य ज्यान ते पूर्व स्थ ते निवस	और विविध्यक्त के उपयोग दिया उत्तर के भी करते हैं। में सू			