



PUSHPANJALI HOSPITAL



(A Unit of Pushpanjali Medicare Pvt. Ltd.)
Rajesh Pilot Chowk, Garhi Belni Road, Rewari-123401 (Haryana), India
Phone No +91-1274-263300, 260021
E-mail : pushpanjalihospitalrewari@gmail.com, CIN: U85110DL1987PTC207727

Dr Kamal

HISTO PATHOLOGY REQUISITION SLIP

Date 3-7-24

Name Dr. Kamal's Dept. Case Raju Singh

Age 53 yf Sex F Address khohra

UHID 145099 Admission No. 7742486359

Specimen 03521 Site _____

Brief Relevant Clinical History x/1/0 (R) Early functional kidney

Brief Operative Note Specimen of (R) Nephrectomy

Any Relevant Special Investigation _____

CYTOLOGY REQUISITION SLIP

Cytology Pap smear _____

Clinical Finding and History _____ LMP / Any other _____

Normal / Post Menopausal / Suspicious Lesion / Other _____

Site of Sample _____
Cervix / Post fornix, Lat Vag wall / endo Cervix _____

Ref. Dr. Yogesh



PUSHPANJALI HOSPITAL



(A Unit of Pushpanjali Medicare Pvt. Ltd.)

Rajesh Pilot Chowk, Garhi Bolni Road, Rewari-123401 (Haryana), India

Phone No +91-1274-263300, 260021

E-mail : pushpanjalihospitalrewari@gmail.com, CIN: U85110DL1987PTC207727

Ref No.	PDC/CT/UHID145099	Date	01-07-2024
Patient's Name	Mrs. Bimlesh Devi	Age & Sex	53Y/F
Referred By	Dr. Kamal	Test Done	CT

NCCT KUB

The examination was conducted on SIEMENS multidetector CT (MDCT) scanner. Serial axial sections were obtained from KUB region. Multiplanar reformations were also done.

Right kidney is small in size (6.3x3cm). Right side DJ stent is seen in situ. Mild inflammatory strandings are seen in right perinephric and periureteric region.

A simple cyst of size 20x20mm is noted in mid pole of left kidney.

Left kidney is normal in size (11.5x5cm).

Both kidneys are otherwise normal.

The bilateral ureters are normal in calibre. No evidence of any ureteric calculus is seen on either side.

Urinary bladder appears normal. No evidence of any intraluminal calculus is seen.

Please correlate clinically.

Dr. Ritesh Garg
M.D. (Radio-diagnosis).





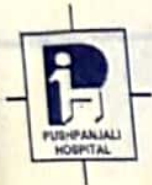

PUSHPANJALI HOSPITAL



(A Unit of Pushpanjali Medicare Pvt. Ltd.)

Rajesh Pilot Chowk, Garhi Bolni Road, Rewari-123401 (Haryana), India

Phone No +91-1274-263300, 260021

E-mail : pushpanjalihospitalrewari@gmail.com, CIN: U85110DL1987PTC207727

Name : Ms. Brindlish UHID No. : 125099 IPD No. : 03521
 Sex : 53 yr Bed No. : D.O.A. 7-7-24 D.O.S. 8-7-24

OPERATION THEATRE NOTES

Surgeon In-charge : Dr. Kamal Anesthetist : Dr. Mohit
 Assistant Surgeon : Dr. Yogesh OT Technician :
 OT Staff : Type of Anaesthesia : GA
 Pre-Operative Diagnosis : (RT) Poorly functioning kidney
 Post-Operative Diagnosis :
 Procedure Name : lap. (RT) Nephrectomy
 Operation Started at : Operation Finished at : Duration :
 Sponge Count : Whome :

Operative Notes : findings :- [(RT) small sized kidney
Dense perinephric adhesions]

Procedure :- After R/D of ports, 1 ASP, above mentioned ports were made after creating pneumoperitoneum. (RT) kidney mobilized by with Cottle-Brasch Manoeuvre. U-identified & traced proximally upto hilum. Dissection at Hilum done. Double Hemolock clips applied at afferent vein. Kidney circumferentially mobilized. Using above mentioned incisions, specimen retrieved. 24fr Abdominal drain placed. wound closed in layers. ASP done

Organ Exploded :
 Specimen Sent for histopathology (if any) :
 Immediate post-operative condition : Good.

Surgeon's Signature : [Signature]
 Date & Time : 8/7/24 (am / pm)