



# PUSHPANJALI HOSPITAL

(A Unit of Pushpanjali Medicare Pvt. Ltd.)

Rajesh Pilot Chowk, Garhi Bolni Road, Rewari-123401 (Haryana), India

Phone No +91-1274-263300, 260021

E-mail : pushpanjalihospitalrewari@gmail.com, CIN: U85110DL1987PTC207727



## HISTO PATHOLOGY REQUISITION SLIP

Date 07/07/24

Name MRS ANITA KUMARI w/o Ajay KUMAR

Age 38 yrs Sex Female Address Sec 1 (Rewari)

Admission No. 143542  
IPD No - 03512

Specimen Site Mob :- 9466492790

Relevant Clinical History



① Rt tube } for I/P

Operative Note



② left tube }

B/c tubectomy specimen

Relevant Special Investigation

## CYTOLOGY REQUISITION SLIP

Cytology Papsmear

Clinical Finding and History..... LMP / Any

Pre / Post Menopausal / Suspicious Lesion / Other

Type of Sample

Ex / Post fomix, Lat Vag wall / endo Cervix

Ref. Dr.....



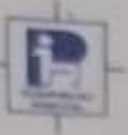

# PUSHPANJALI HOSPITAL



(A Unit of Pushpanjali Medicare Pvt. Ltd.)

Rajesh Pilot Chowk, Garhi Bolni Road, Rewari-123401 (Haryana), India

Phone No +91-1274-263300, 260021

E-mail : pushpanjalihospitalrewari@gmail.com, CIN: U85110DL1987PTC207727

Ref No	PDC-USG/OPC/UHD001877	Date	15-06-2024
Patient's Name	Mrs. Anta w.o Ajay Kumar	Age & Sex	35Y/F
Referred By	Dr. Kiran Yadav	Test Done	USG+

## OBSTETRICS SCAN

LMP: 16-10-2023 (Gestational age by L.M.P. 34wks 5days)

Scan shows single foetus with cephalic presentation.  
 Foetal cardiac activity and foetal movements are seen. FHR: 159BPM.  
 No obvious gross congenital anomaly (brain, spine & abdomen) is seen at present in present fetal position.  
 Amniotic fluid is adequate (AFI)=14.0cm)

Parameter	Measurement	Gest Age	
BPD	8.27cm	33weeks	2days
Head Circumference	30.17cm	33weeks	3days
Abd Circumference	31.99cm	35weeks	6days
Femur length	6.77cm	34weeks	6days

Foetal wt is 2586 ± 387gms.  
 Computed mean gestational age is 34weeks 3days.  
 EDD by USG is 24/07/2024  
 Placenta is anteriorly located and is in upper segment. Placental maturity is grade 'II'  
 No loop of cord seen in fetal neck region.

**IMPRESSION :** Single live intrauterine pregnancy of 34Weeks 3days ± 1 week.

*I, Dr. Ritesh Garg, declare that while conducting ultrasonography on this patient, I have neither detected nor disclosed the sex of her fetus to anybody in any manner.*

Dr. Ritesh Garg  
 MBBS MD (Radiodiagnosis)  
 Consultant Radiologist

संवेदनी महिला की घोषणा

मैं संवेदनी Anta w.o Ajay Kumar घोषणा करती हूँ की मैंने अल्ट्रासाउंड/साफी/उपचार विषय आदि करताकर अपने भ्रूण के लिंग की जांच नहीं करता/करती है। भ्रूण लिंग के विषय में हमारी डॉक्टर से कोई बातचीत नहीं हुई है।

संवेदनी महिला के उपचारकर्ता/अभ्युक्त



# PUSHPANJALI HOSPITAL



(A Unit of Pushpanjali Medicare Pvt. Ltd.)  
Rajesh Pilot Chowk, Garhi Bolni Road, Rewari-123401 (Haryana), India  
Phone No +91-1274-263300, 260021  
E-mail : pushpanjalihospitalrewari@gmail.com, CIN: U85110DL1987PTC207727

Patient Name : MRS ANNA KUMAR UHID No. : 143542 IPD No. : 03572  
Age / Sex : 36y/F Bed No. : \_\_\_\_\_ D.O.A : 07/07/2024 D.O.S : 07/07/2024

## OPERATION THEATRE NOTES

Surgeon in-charge : Dr Kian Anesthetist : Dr Aditi  
Assistant Surgeon : \_\_\_\_\_ OT Technician : Rakesh Dera  
OT Staff : \_\_\_\_\_ Type of Anaesthesia : SA

Pre-Operative Diagnosis : \_\_\_\_\_

Post - Operative Diagnosis : \_\_\_\_\_

Procedure Name : em USG Bk tubectomy LSA

Operation Started at : \_\_\_\_\_ Operation Finished at : \_\_\_\_\_ Duration : \_\_\_\_\_

Sponge Count : \_\_\_\_\_ Whome : \_\_\_\_\_

### Operative Notes :

pt laid in supine LSA. Ports cleaned & draped. SAC put in. Ped Pfument ucma taken and opened in layer. vx fold spread. Kaha ucma taken. Baby delivered as vx cut. Baby handed over to paediatrician. Placenta delivered complete - membrane. uterine returned - rechecked w/ cont. Bk tubectomy done - modified Pomeroy's method. Cont complete. Hemostasis complete. And closed in layers.

Organ Explored : \_\_\_\_\_

Specimen Sent for histopathology (if any) : \_\_\_\_\_

Immediate post-operative condition : \_\_\_\_\_

Surgeon's Signature : [Signature]

Date & Time : \_\_\_\_\_ (am / pm)

