



PUSHPANJALI HOSPITAL



(A Unit of Pushpanjali Medicare Pvt. Ltd.)

Rajesh Pilot Chowk, Garhi Bohri Road, Rewari-123401 (Haryana), India

Phone No +91-1274-263300, 260021

E-mail : pushpanjalihospitalrewari@gmail.com, CIN: U85110DL1987PTC207727

HISTO PATHOLOGY REQUISITION SLIP



Date 6/7/2022

Name Maysa S/o Armed Singh

Age 60y Sex F Address 153336

Admission No 941689122

3466

Specimen Site

Relevant Clinical History

Gall Bladder.

Relevant Operative Note

Relevant Special Investigation

CYTOLOGY REQUISITION SLIP

Cytology Papsmear

Clinical Finding and History LMP / Any other

Pre / Post Menoposal / Suspicious Lesion / Other

Site of Sample

Ex / Post fornix, Lat Vag wall / endo Cervix

Ref. Dr.



TEST REQUISITION FORM

Unique Identifier

Test Name/Test Code

(Please refer to the Directory of Services for C

tails

Maya
GOLF

Last Name: 153336

Gender: Male Female

Contact No.

Contact No.

Screening-Date of Birth:

DD MM YYYY

kg. Height: ft inches, LMP

Link Laboratory Report

-
- HPE Small
-
-
-
-
-
-
-
-

Information

Pushpanjali Rewar

Instructions to Laboratory/Cl

t:

Received: Receipt No.:

Due: Due:

Payment: Cash Cheque Credit ePlatform

Sent Specimen Information

To: Sent R



Center

Type Received (For MolQ use only)

EDTA/FL/CIT

EDTA

Fluoride

Heparin

Sodium Citrate

- Bone Marrow
- FN Aspirate
- Tissue Formalin
- Paraffin Block
- Smear
- Slide (H & E)
- Pus
- Blood Culture Bottle
- CSF
- Fluid
- BAL
- Sputum
- Urine
- Stool
- Swab
- Others

Sample Type/ Source:

Specimen Information (For MolQ use only)

Temperature: Ambient Refrigerated Frozen

Time:

No. of vials/container:

1

2

Signature of Accessioning Officer(s)

Total No. of Vials/Container

Specimen Collection Info

Date: 7/7/24 Time:

Fasting: Yes No

Collection by: Surender

Urine Volume:

I hereby authorize MolQ Laboratory to use and share with affiliates, my personal information including but not limited to any information from the test or services etc. Medical records/information, to the extent applicable by laws and regulations, will be kept confidential and used for the left over specimens for immediate research and in future research of any kind and at any time in the future. I agree to the use of the samples used for research will be coded to maintain confidentiality and will be discarded as per the rules and regulations specified by MolQ Laboratory, patient's identity will remain confidential.



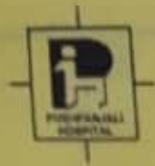

PUSHPANJALI HOSPITAL



(A Unit of Pushpanjali Medicare Pvt. Ltd.)

Rajesh Pilot Chowk, Garhi Bolni Road, Rewari-123401 (Haryana), India

Phone No +91-1274-263300, 260021

E-mail : pushpanjalihospitalrewari@gmail.com, CIN: U85110DL1987PTC207727

Patient Name : Ms: Maya UHID No. : 153336 IPD No. : 29-03466
 Age / Sex : 60 Y / F Bed No. : D.O.A. : 06/7/24 D.O.S. : 06/7/24

OPERATION THEATRE NOTES

Surgeon In-charge : Anesthetist :
 Assistant Surgeon : OT Technician :
 OT Staff : Type of Anaesthesia :
 Pre-Operative Diagnosis : SYMPTOMATIC GALL STONE DISEASE
 Post - Operative Diagnosis :
 Procedure Name : LAP CHOLECYSTECTOMY
 Operation Started at : Operation Finished at : Duration :
 Sponge Count : Whome :

Operative Notes :

- OT Findings -
1. GB distended
 2. A large stone noted in GB lumen
 3. Cystic duct and artery clipped

Organ Exploded : GB
 Specimen Sent for histopathology (if any) :
 Immediate post-operative condition : stable

Surgeon's Signature : [Signature]
 Date & Time : (am / pm)



PUSHPANJALI HOSPITAL



(A Unit of Pushpanjali Medicare Pvt. Ltd.)

Rajesh Pilot Chowk, Garhi Bolni Road, Rewari-123401 (Haryana), India

Phone No +91-1274-263300, 260021

E-mail pushpanjalihospitalrewari@gmail.com, CIN: U85110DL1987PTC207727

Ref No	PDC/USG/OPC/UHID15336	Date	04-07-2024
Patient's Name	Mrs. Maya	Age & Sex	60Y/F
Referred By	Dr. Neeraj	Test Done	USG-

ULTRASOUND REPORT OF WHOLE ABDOMEN

Liver is normal in size and shows **grade I fatty infiltration**. No obvious focal lesion is seen in liver parenchyma. Intra hepatic biliary channels are not dilated. **Portal vein** is normal. **The CBD is not dilated.**

Gall bladder is partially distended. A **floating calculus of size 14.7mm** is noted in lumen of gall bladder.

Pancreas is normal in size & echotexture with no e/o focal lesion.

Spleen is normal in size and echotexture. No focal lesion is seen.

Right Kidney is normal in size, shape & echotexture. Cortico-medullary differentiation is well maintained. No e/o calculus or hydronephrosis is seen on right side.

Left Kidney is normal in size, shape & echotexture. Cortico-medullary differentiation is well maintained. No e/o calculus or hydronephrosis is seen on left side.

Urinary bladder is well distended. The lumen is echofree with no e/o any calculus or mass lesion.

Uterus is anteverted and normal in size. Myometrium shows normal echo-pattern. No focal space occupying lesion is seen. Endometrial echo is normal. Endometrial thickness is 6 mm.

Both ovaries are visualised and are normal. No adnexal mass is seen.

No free fluid is seen in pouch of douglas.

No e/o ascites seen.


No e/o obvious abdominal lymphadenopathy is seen.

No USG e/o appendicitis is seen.

IMPRESSION :

- **Cholelithiasis.**
- **Grade I fatty liver.**

Adv: clinical correlation.


Dr. Ritesh Garg
MBBS MD (Radiodiagnosis)
Consultant Radiologist