

Booking Date 20/03/2024
Name: SARA BEGUM
Barcode: 105200642

Patient ID: 042403200005
Age: 64 years

Sample Date 20/03/2024
Sex: F

Immunohistochemistry

Clinical Details: Left inguinal region

Specimen Details: IHC done on blocks no. MOLQ B- 960/24

Microscopic Findings:

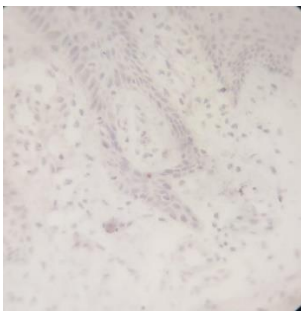

ER

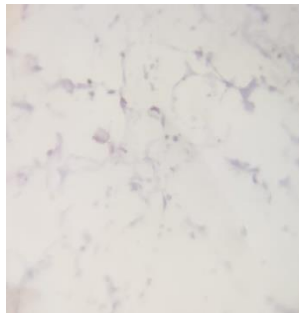

PR

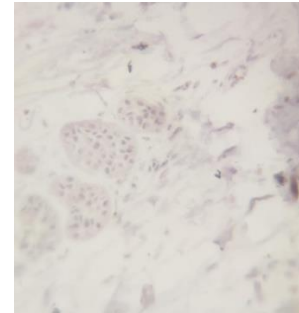

HER 2 NEU

Microscopic Findings:

Estrogen Receptor α (ER)

- % Cells immunoreactive – 0%
- Intensity- Not seen
- Internal control-Positive
- Interpretation- Negative

Progesterone Receptor (PR)

- % Cells immunoreactive – 0%
- Intensity- Not seen
- Internal control-Positive
- Interpretation- Negative

Her2 neu

- Total Score- 0
- Interpretation- Negative

Results

1. Estrogen Receptor α - Negative
2. Progesterone Receptor- Negative
3. Her-2/neu- Negative.