

Booking Date 23/02/2024 **Patient ID:** 042402230012 **Reporting Date** 27/02/2024
Name: : GULSHANA BEGUM TANMARG **Age:** 60 years **Sex:** F
Barcode: 105226420

Immunohistochemistry No: - MOLQ IHC- 005/24

Clinical Details: Stomach biopsy (signet ring cell carcinoma)

Specimen Details: IHC done on blocks no. S- 157/24
IHC NO – 005/24

Microscopic Findings:

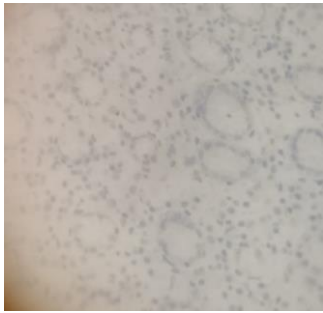

HER 2 NEU

Microscopic Findings:

Her-2 neu

- % Cells immunoreactive -00%
- Intensity-score -00
- Total score -00
- Internal control -Positive
- Interpretation- Negative

Result

1. Her-2 neu- Negative

Reviewed by



Dr. Gulshan Yadav, MD
Pathology



Booking Date 23/02/2024 **Patient ID:** 042402230012 **Reporting Date** 27/02/2024
Name: : GULSHANA BEGUM TANMARG **Age:** 60 years **Sex:** F
Barcode: 105226420
