

Date of Report 06-09-2023
PRISCA 5.2.0.13

| Patient Data | |
|--------------------|---------------|
| Name | MRS NEHA BEDI |
| Birthdate | 17-03-1998 |
| Age at Sample date | 25.5 |
| Gestational age | 13+4 |

| Correction factors | |
|--------------------|-------------|
| Fetuses | 1 IVF |
| Weight in kg | 50 Diabetes |
| Smoker | NO Origin |

| | | |
|---------|---------------------|---------|
| unknown | Previous trisomy 21 | unknown |
| NO | Pregnancies | unknown |
| Asian | | |

| Biochemical Data | | | Ultrasound Data | |
|------------------|-------------|----------|-----------------|------------------|
| Parameter | Value | Corr Mom | Gestational age | 13+3 |
| PAPP-A | 4.52 mIU/ml | 0.46 | Method | CRL (<>Robinson) |
| fb-hCG | 17.2 ng/ml | 0.59 | Scan date | 04-09-2023 |

| Risks at sampling date | | Ultrasound Data | |
|--------------------------|----------|--------------------------------|---------------------|
| Age Risk | 1:974 | Crown rump length in mm | 73.6 |
| Biochemical T21 risk | 1:2825 | Nuchal translucency MoM | 0.77 |
| Combined trisomy 21 risk | <1:10000 | Nasal bone | Ossified Nasal Bone |
| Trisomy 13/18 + NT | <1:10000 | Sonographer | DR.DHRUV TANEJA |
| | | Qualifications in measuring NT | MBBS |

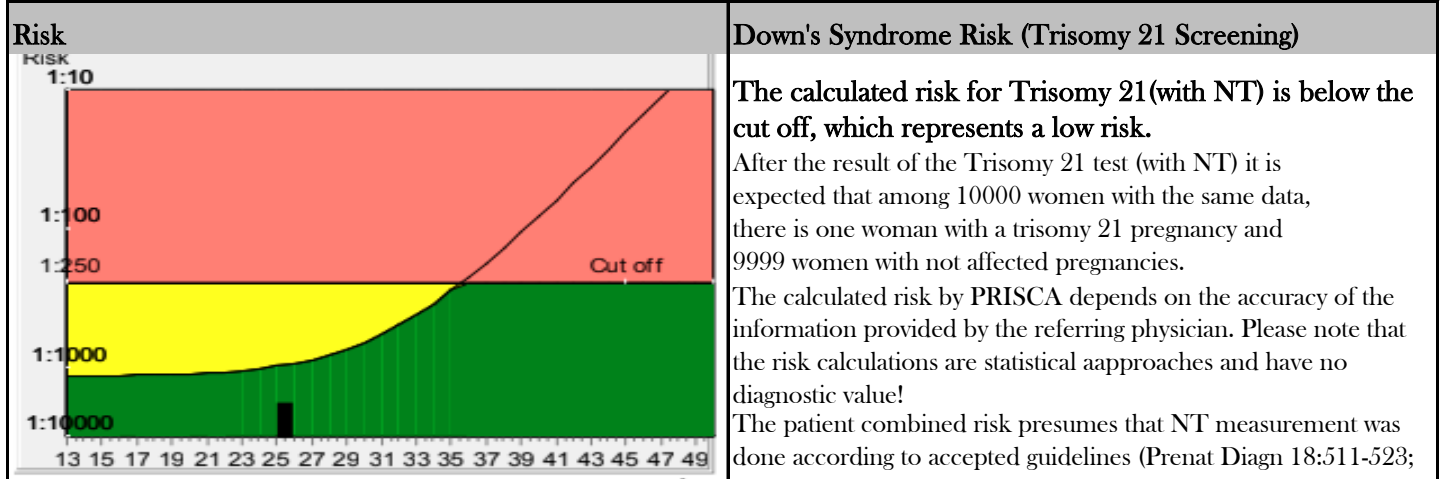

| | |
|---|--|
| <p>Trisomy 13/18+NT</p> <p>The calculated risk for Trisomy 13/18 (with NT) is <1:10000 , which indicates a low risk</p> | <p>The laboratory cannot be hold responsible for their impact on the risk assessment! Calculated risks have no diagnostic values</p> |
|---|--|

 Risk Above Cut Off

 Risk above Age Risk

 Risk below Age risk