

Booking Date 12/08/2023  
Name: Ms. PARAMJIT KAUR  
Barcode: 11059655

Patient ID: 012308120019  
Age: 57 years

Sample Date 22/08/2023  
Sex: F

**Immunohistochemistry No: - MOLQ IHC- 014/23**

**Clinical Details:** Right breast- Invasive Ductal Carcinoma (NOS)

**Specimen Details:** IHC done on blocks no. MOLQ B- 3448/23 Block I.

**Microscopic Findings:**

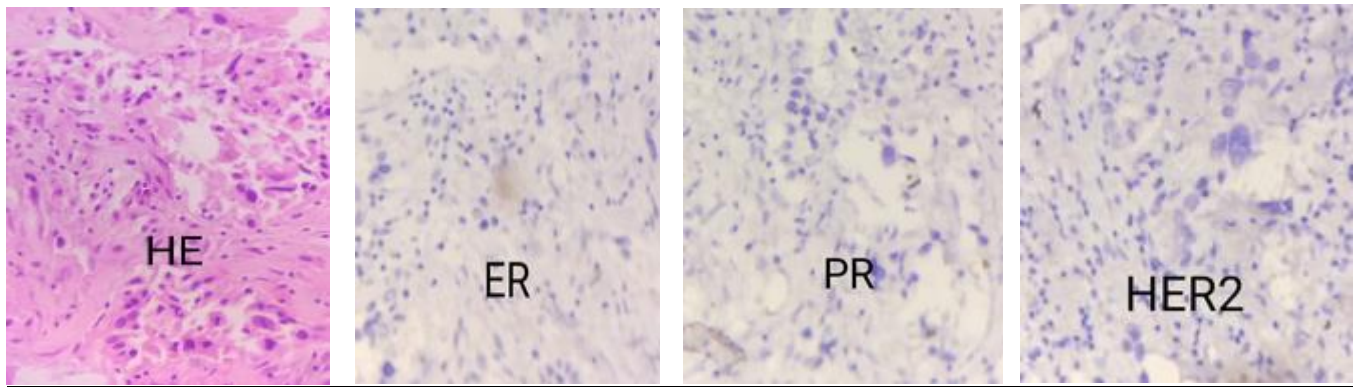

**Microscopic Findings:**

**Estrogen Receptor  $\alpha$  (ER)**

- % Cells immunoreactive – 00%
- Intensity- Not seen
- Internal control-Positive
- Interpretation- Negative

**Progesterone Receptor (PR)**

- % Cells immunoreactive – 00%
- Intensity- Not seen.
- Internal control-Positive
- Interpretation- Negative

**Her-2/neu**

- Total Score- 0
- Interpretation- Negative

**Results**

1. Estrogen Receptor  $\alpha$ - Negative
2. Progesterone Receptor- Negative
3. Her-2/neu- Negative.