

Date of Report 08/01/2023
PRISCA 5.1.0.17

Patient Data	Value		
Name	MRS. FARHAT JAHAN	Patient ID	012301060208
Birthday	28/07/1998	Sample ID	11482141
Age at delivery	24.08	Sample Date	06/01/2023

Correction factors			
Fetuses	1	IVF	unknown
Weight in kg	63	Diabetes	NO
Smoker	NO	Origin	Asian
		Previous trisomy 21	unknown
		Pregnancies	unknown

Biochemical Data			Risks at sampling date	
Parameter	Value	Corr MoM		
AFP	22.8 ng/ml	0.41	Age Risk	1:1387
uE3	1.64 ng/ml	1.16	Biochemical Trisomy 21 Risk	1:597
hCG	21310.5 mIU/ml	1.13	Neural Tube Defect Risk	Low risk area
Inhibin	232.4 IU/ml	1.49	Trisomy 18	<1:10000

Ultrasound Data		Down's Syndrome Risk (Trisomy 21 Screening)
Gestational age	19+2	<p>The calculated risk for Trisomy 21 is below the cut off which represents a low risk.</p> <p>After the result of the Trisomy 21 test it is expected that among 597 women with the same data, there is one woman with a trisomy 21 pregnancy and 596 women with not affected pregnancies.</p> <p>The calculated risk by PRISCA depends on the accuracy of the information provided by the referring physician. Please note that the risk calculations are statistical approaches and have no diagnostic value!</p>
Method	BPD (<>Hadlock)	



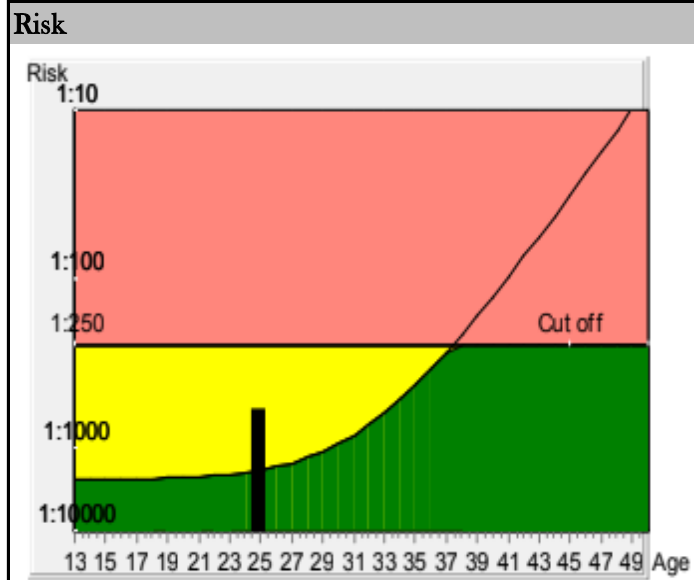

Trisomy 18

The calculated risk for Trisomy 18 is <1:10000, which indicates a low risk

Neural Tube Defect (NTD) Screening

The corrected MoM for AFP (0.41) is located in the low risk area for neural tube defects.

The laboratory can not be held responsible for their impact on the risk assessment! Calculated value has no diagnostic value!