



**SAHAI CLINIC & DIAGNOSTICS ULTRASOUND CENT**



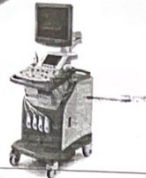

**DR. SAMRITI SHARMA**

MBBS, DNB, RADIODIAGNOSIS  
CONSULTANT RADIOLOGIST  
SPECIALIST IN WOMEN'S HEALTH IMAGING

RE  
ALS  
ector-43  
4-4585572  
com

Patient name	Mrs. KARUNA GUPTA	Age/Sex	26 Years / Female
Patient ID	291220220002	Visit no	1
Referred by	Dr. PALLAVI VASAL	Visit date	29/12/2022
LMP date	28/09/2022, LMP EDD: 05/07/2023[13W 1D]		

**OB - First Trimester Scan Report**

Indication(s)

**ULTRASOUND: EARLY MORPHOLOGY SCAN (LEVEL-I SCAN)**

Real time B-mode ultrasonography of gravid uterus done.

Route: Transabdominal

Single intrauterine gestation

**Maternal**

Cervix measured 3.40 cm in length.

Internal os is closed.

Left uterine artery shows high resistance flow with mean PI of bilateral uterine arteries 2.2(86 percentil

Right Uterine 1.63 (54%)

Left Uterine 2.78

Mean PI 2.205 (86%)

**Fetus**

**Survey**

Placenta - Posterior

Placenta is posterior 1.5 cm away from internal os, Grade I in maturity. No retroplacental collection is s

Liquor - Normal

Umbilical cord - Two arteries and one vein

Fetal activity present

Cardiac activity present

Fetal heart rate - 167 bpm

**Biometry(Hadlock, Unit: mm)**

CRL 57.7, 12W 2D (7%)

BPD 18.5, 12W 5D (22%)

HC 65.4, 12W 4D (4%)

AC 57.83, 12W 4D (44%)

FL 6.8, 12W 1D (8%)

**Fetal doppler**

Ductus Venosus PI 0.66 (21%)

IT - 16 mm

**FACILITIES**

Routine Ultrasound | 3D/4D Ultrasound | NT SCAN | LEVEL II SCAN | Color Doppler | T  
Breast Ultrasound & Liver Elastography (Fibroscan) | Health Checkup | ECG & Lab Facili

CC 1, Club 5, Phase-5,  
Golf Course Road, Gurugram (Haryana)

7210000222, 0124-4066222

sahaclinic@gmail.com

MONDAY TO SATURDAY

MORNING : 09:30AM TO 2:00 PM

EVENING : 04:30 TO 7:30 PM

SUNDAY - BY APPOINTMENT ONLY

ale  
e).  
een.  
com  
com  
TIM  
PM  
PM  
ILY  
na, India.  
BLE