
Booking Date 21/06/2022
Name: Mrs. **BABITA BHATI**
Barcode: 11186046

Patient ID 012206210231
Age: 43 years

Sample Date 22/06/2022
Sex: F

Ref By: Horizon Diagnostic, FBD

LIQUID BASED CYTOLOGY

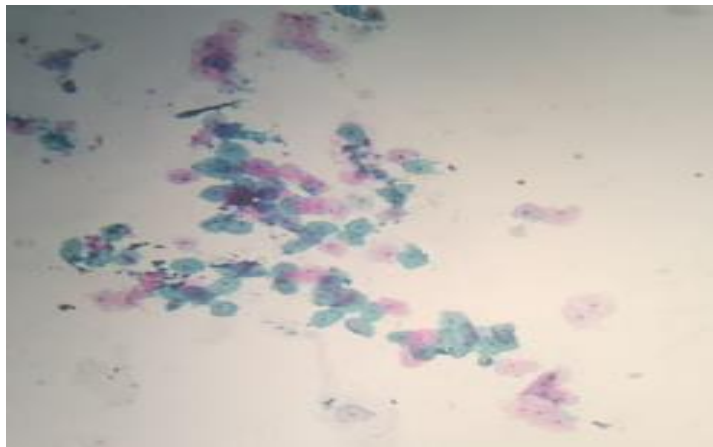

CYTOLOGY-THIN PREP LIQUID (LBC)

Specimen-

MOLQ-C-667-2022
Liquid based cytology

System-

BETHESDA 2014

Microscopy-

Smear examined shows superficial, intermediate and few parabasal squamous cells with round nucleus. Background shows mild inflammatory cells.

Impression-

INFLAMMATORY SMEAR