

---

**Booking Date** 15/06/2022  
**Name:** Mrs. MAMTA NAGAR  
**Barcode:** 11166417

**Patient ID** 012206150235  
**Age:** 47 years

**Sample Date** 16/06/2022  
**Sex:** F

**Ref By:** Horizon Diagnostic, FBD

---

### LIQUID BASED CYTOLOGY

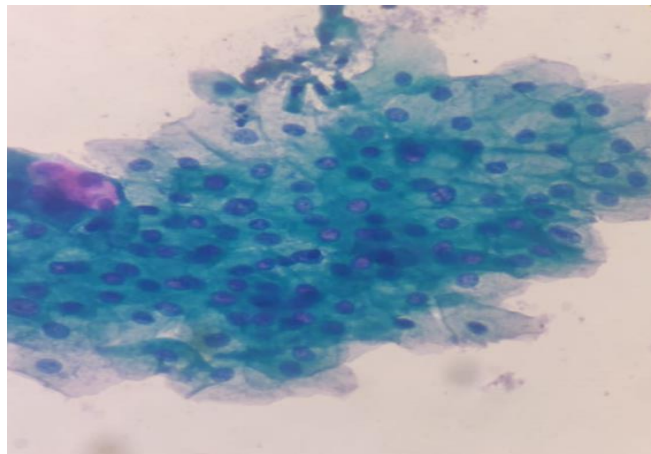

#### **CYTOLOGY-THIN PREP LIQUID (LBC) \***

##### **Specimen-**

MOLQ-C-653-2022  
Liquid based cytology

##### **System-**

BETHESDA 2014

##### **Microscopy-**

Smear examined shows superficial, intermediate and few parabasal squamous cells with round nucleus. Background shows mild inflammatory cells.

##### **Impression-**

**INFLAMMATORY SMEAR**