

Patient name	Mrs. SAKSHI CHADHA	Age/Sex	34 Years / Female
Patient ID	E30237-22-03-26-2	Visit No	2
Referred by	Dr. Ruchi Tandon	Visit Date	27/04/2022
LMP Date	01/02/2022 LMP EDD: 08/11/2022		

OB - First Trimester Scan Report

Real time B-mode ultrasonography of gravid uterus done.

Route: Transabdominal

Single intrauterine gestation

Case History

Gravida - 1

Maternal

A large thin walled anechoic cyst is seen in POD more in the left adnexa. It measures 71x64mm. No solid component or vascularity is seen within - Likely simple parovarian cyst.

Right uterine PI : 1.06.

Left uterine PI : 1.1.

Mean PI : 1.08 (5%ile)

Fetus

Survey

Placenta - Anterior

Lower inferior limit reaching almost till the os.

Liquor - Normal

Fetal activity present

Cardiac activity present

Fetal heart rate - 162 bpm

Biometry(Hadlock)

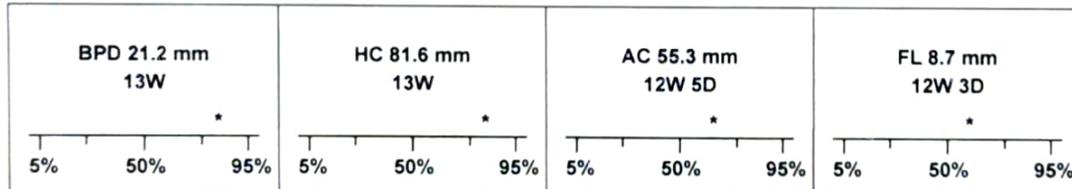

CRL - 58 mm(12W 1D)

Patient name	Mrs SAKSHI CHADHA	Age/Sex	34 Years / Female
Patient ID	E30237-22-03-26-2	Visit No	2
Referred by	Dr. Ruchi Tandon	Visit Date	27/04/2022
LMP Date	01/02/2022 LMP EDD: 08/11/2022		

Aneuploidy Markers

Nasal Bone Present

Nuchal translucency : 1.7 mm Normal.

Ductus venosus Normal flow

Tricuspid regurgitation : no gross tricuspid regurgitation seen. however needs to be evaluated again at 16 weeks for confirmation.

Fetal Anatomy

Intracranial structures appeared normal

Neck appeared normal

Spine appeared normal. No evidence of significant open neural tube defect

Fetal face appeared normal

Bladder appeared normal.

All long bones appeared normal for the period of gestation

Fetal doppler

Ductus Venosus PI : 0.88

Impression

Single live fetus of 12 weeks & 6 days gestational age with normal early morphology scan. Uterine artery blood flow are normal (however this needs detailed evaluation at 18-20 weeks).

Note: Not all fetal anomalies can be detected on an ultrasound scan

I, the undersigned declare that while conducting ultrasound on Mrs. Sakshi Chadha, I have neither detected, nor disclosed the sex of her fetus to anybody in any manner.

DR. MONICA CHHABRA
CONSULTANT RADIOLOGIST



