

GEETA HOSPITAL

GEETA HOSPITAL

(ISO 9002-2008 Certified) Multispeciality Hospital (A UNIT OF DEI GRATIA HOSPITAL) Near HUDA Market, Sector-28, Faridabad



Ph: 0129-4047396 Mob.: 8178585390

Date	26/10/2021	Srl No. 1012	Mobile No.	
Name	MRS. RINKI	Age 24 Yrs.	Sex Female	
Ref. By	DR. VANITA GOEL	UHID		

OBSTETRICAL ULTRA SOUND

LMP: 26/07/2021

Scan shows single foetus of 13wks 4day.

CRL ~74mm.

Foetal cardiac activity 158/min.

Placenta is fundal and posteriorly located.

Amniotic fluid is adequate.

Spinal cord is normal.

Nuchal translucency is 1.1mm.

Nasal bone is visualized, length measures ~3.6mm.

Cx ~2.8cm.

IMPRESSION : Ongoing Pregnancy.

Note: All fetal congenital anomalies cannot be ruled out on an ultrasound examination. This information is based on interpretation of images and is not the diagnosis and should be correlated with clinical details and other investigations. Declaration of the doctor doing ultrasound examination: I the undersigned declare that while conducting the ultrasound on Mrs. rinki , I have neither detected nor disclosed the sex of the fetus to anyone in any manner. (This does not include foetal echo)

51 LH& 13201A

Radiologist

PAGE 1 of 1

Search & Subscribe "Geeta Hospital Faridabad" On 🚺 YouTube For Latest Videos, Reviews of Patients

Sunday Evening OPD Closed Only Emergency Geeta Hospital Normal Delivery Rate 90.5%

Ultrasound Report

NT me: Rinki D: 42288-21-10-26-8 Birth Date: Sex: F









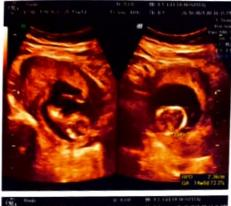

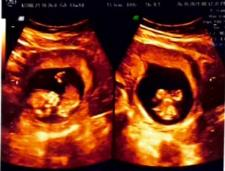

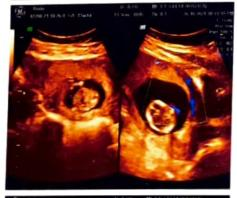

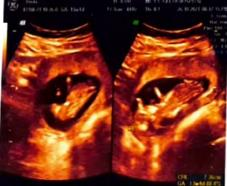

EXAM

Accession #: Exam Date: 26/10/2021 Exam Type: Sonographer:

