

Dr. Rajat Gupta
 MCh, FRCR (Gen Surg.)
 MCh (Plastic Surg.)
 Assistant Director, Senior Lecturer (Cosmetic Surgery)
 Indian Hospital East Park, South (Cosmetic Surgery)
 Reg No.: 1802000102

Self
 10/11
 2/3



GYNACOMASTIA

Name: Jai Age: 18y Date: 28/9/2021

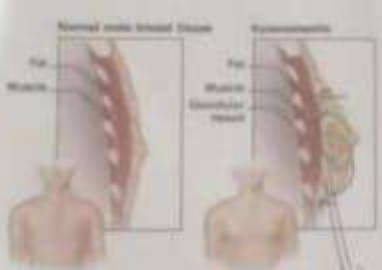

*Compression garment 446 cm
 2-2.54*

30

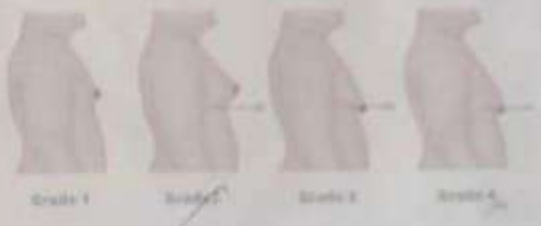

- Examination Findings:**
- Grade II
 - Skin Quality -
 - Desiring Flank contouring -
 - Glandular/ Fibrous component +
 - Asymmetry -
 - Any other deformity -
 - Need for Body Tite -



Doctor's Signature / Stamp

<p><input type="checkbox"/> GNH EXCEL <small>MEDICAL CENTRE</small> B-11, East Shalimar Bagh, Delhi Timing: Mon to Sat 7 to 8 PM</p>	<p><input type="checkbox"/> skinnovation Clinics <small>The World of Aesthetics</small> B-11, Gurgaonwala Town, Part-1 Ring Road, Delhi - 110009 Timing: Mon to Sat 4 to 6:30 PM</p>	<p>ROSEWALK <small>Hospital</small> N-88, Block N, Panchsheel Park North, Panchsheel Park, New Delhi, Delhi 110017</p>
--	---	---

For Appointments: +91 9858439617 / +91 9252711711 | WebSite: drrajgupta.com
 E-mail: contact@drrajgupta.com/skinnovationclinics@gmail.com

Indications:

Breaking the gland into small pieces and Skin Tightening

- Assisted MicroAire
- Sound Assisted VASER
- Enhanced Body Tite

Types:

Diabetes Mellitus: _____ Hypertension: _____

Chronic illness / Medication: _____

Previous Surgery: _____

Allergy: _____

Hereditary / Ayurvedic: _____

Alcohol intake: _____ Green Tea: _____

Psychological / Pysychiatric disturbance: _____

Investigations:

- Complete Haemogram
- RE5/HbA1c
- KFT
- Anti HIV, Anti HCV, HbsAg
- PT / INR
- APTT
- Chest X-Ray
- ECG
- Ultrasound Abdomen

Covid 19 PCR
+ve