



GOYAL ULTRASOUND & DIAGNOSTIC CENTER

Opp. Devi Lal Stadium, Delhi Alwar Road, Sohna, Gurugram (Haryana)
 Ph. : 0124- 2977196 Mob : 9671823023, 9671776096
 E-mail : goyalusgdc@gmail.com

REF NO.	54046	DATE	06/09/2021.
PATIENT'S NAME	MRS... NIKITA W/O AAKASH	AGE & SEX	20 YRS / F
REFERRED BY	MAITRI MEDICARE	TEST DONE	USG OBS LEVEL II

OBSTETRICS LEVEL -II ULTRASOUND REPORT

Ultrasound done per abdomen with 3.75 MHZ transducer reveals-
 Single live, intrauterine foetus seen.
 Foetal tone and breathing movements are normal.
 Cardiac activity is present, regular, about **141 beats per minute** with normal variables.
 Placenta is posterior Grade-0 homogenous and in upper uterine segment and well away from internal os.
 Liquor is adequate.

MEASUREMENT :-

B.P.D	4.22cm	18 wks 5 days
HC(Headlock)	15.99cm	18 wks 6 days
Femur Length (FL)	2.90cm	18 wks 6 days
Fetal Abdominal Circumference (FAC)	12.62cm	18 wks 2 days
OFD (HC)	5.83cm	
Estimated Fetal Body Weight (EFBW)	247.06+/-37.06gm	
HC/AC	1.27(normal range 1.06-1.23)	
FL/AC	22.98 (Normal range 20-24)	
FL/HC	18.14(Normal range 18.4 to 20.2)	

No microcephaly is seen. Both lateral ventricles are normal in size.
 Normal appearance of choroid plexus is seen. Intra Hemispheric distance is equal. Posterior fossa normal.
 Nuchalfold thickness is normal.
 Cerebeller Diameter is about 18.4mm. Cisterna magna is about 3 mm. No identifiable intra-cranial lesion seen. Entire spine visualized in longitudinal and transverse axis. No sign of spinal bifida seen. Vertebrae and spinal canal are normal.
 Fetal Orbits, nose and mouth appeared normal. Intra-ocular distance is About 9.3mm. Long bones of the limbs also appear normal.
 Thorax appears normal. No evidence of pleural or pericardial effusion.
 Abdominal situs appears normal. Stomach balloon is normal. Bladder is normal. B/L kidneys are normal in location size echogenicity . Abdominal organs appears normal.
 4 chamber foetal heart working and pumping normally.
 Abdominal wall intact. Umbilical cord insertion is normal with three vessels. No umbilical hernia is seen. No foetal ascitis is seen.
 Placental thickness is normal
 I.Os is closed. Cervical length is approx 3.8 cm.
 MCA , Umbilical artery and uterine artery shows normal flow pattern and velocity.





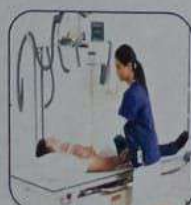

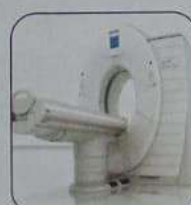

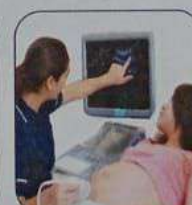

GOYAL ULTRASOUND & DIAGNOSTIC CENTER

Opp. Devi Lal Stadium, Delhi Alwar Road, Sohna, Gurugram (Haryana)
Ph. : 0124- 2977196 Mob : 9671823023, 9671776096
E-mail : goyalusgdc@gmail.com

IMPRESSION:— ONGOING INTRA - UTERINE PREGNANCY OF ABOUT 18 WEEKS 6 DAYS DURATION (+/-1 WEEK).

EDD:-- 01 FEBRUARY 2022.

DECLARATION OF PREGNANT WOMAN

- **MRS . NIKITA** (name of the pregnant woman) declare that by undergoing ultrasonography/Image scanning etc. I do not want to know the sex of my foetus.

➤ **SIGNATURE / THUMB IMPRESSION OF PREGNANT WOMAN.**

DECLARATION OF DOCTOR / PERSON CONDUCTING ULTRASONOGRAPHY/ IMAGE SCANNING

- **DR. RAJVEER SINGH** (name of the person conducting ultrasonography /image scanning) declare that while conducting ultrasonography/image scanning on **MRS. NIKITA** (name of the pregnant woman). I have neither detected nor disclosed the sex of her foetus to any body in any manner.

ALL CONGENITAL ANOMALIES/MALFORMATION OF FETUS CANNOT BE RULED OUT ON ULTRASOUND EXAMINATION DUE TO TECHNICAL LIMITATIONS AND FOETAL POSITION FOR A DETAILED ANOMALY SCAN AND COSMETIC DEFECT DETECTION, FOETAL ECHOCARDIOGRAPHY AND 3D/4D OBSTETRIC SCANIS ADVISED AT HIGHER CENTER.

Dr. Rajveer Singh
M.D. Radiologist
DR. RAJVEER SINGH
Regd. No.-3244
MD RADIOLOGIST
REG NO 3244



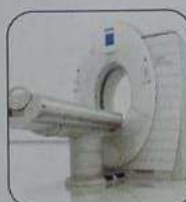

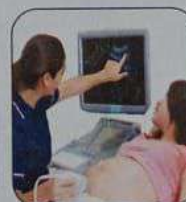

Timing : 8.00 a.m. to 7.00 p.m.

Please contact the center immediately