

Patient Name Ms. FAREESA R/OC.PORA
Age/Sex 45YRS/F
Patient ID 042003150136
Specimen ID MOLQ/B-657-20

Client Name A-One Collection Centre,
Jammu & Kashmir

Specimen Received 15-03-2020
Specimen Type Tissue
Collection Date 15-03-2020
Report Date 19-03-2020

SURGICAL PATHOLOGY REPORT

Gall Bladder

DIAGNOSIS

CHOLECYSTITIS.

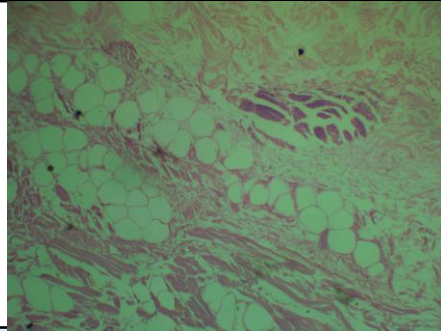

SPECIMEN

Gall Bladder

GROSS

Received autolyzed 7x2 cm long gall bladder. Cut section shows no stones.

Microscopy

Section examined shows ulcerative mucosa and Rokitansky-Aschoff sinuses (irregularly shaped tubular structures lined by cuboidal lining epithelium with round to oval nucleus) with fibrocollagenous tissue and inflammatory cells (lymphocytes).

Note : All biopsy specimen will be stored for 15 (fifteen) days, block and slides for 5 (five) years only from the time of receipt at the laboratory. No request, for any of the above, will be entertained after the due date.

Reference

- i) Rosai and Ackerman's Surgical Pathology.
- ii) Modern Surgical Pathology.



Gulshan Yadav, MD
Consultant Pathologist