

**Patient Name** Mr. M IQBAL R/O DOORU  
**Age/Sex** 40YRS/M  
**Patient ID** 042003150134  
**Specimen ID** MOLQ/B-655-20

**Client Name** A-One Collection Centre,  
Jammu & Kashmir

**Specimen Received** 15-03-2020  
**Specimen Type** Tissue  
**Collection Date** 15-03-2020  
**Report Date** 19-03-2020

## SURGICAL PATHOLOGY REPORT

### Anal Fissure

#### DIAGNOSIS

#### NON-SPECIFIC INFLAMMATION

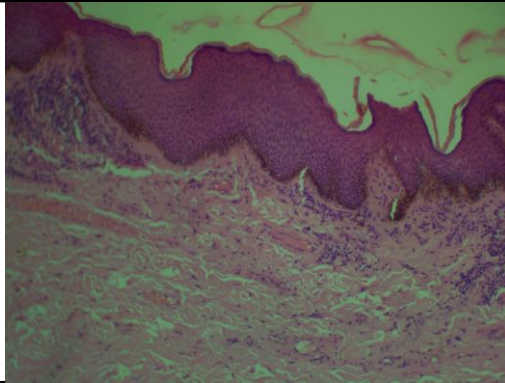

#### SPECIMEN

Anal Fissure

#### GROSS

Received 3x2 cm grayish white tissue piece.

#### Microscopy

Section examined shows squamous lining epithelium with round to oval nucleus. Deeper tissue shows fibrocollagenous tissue, blood vessels and inflammatory cells.

No granuloma seen. No malignant cells seen.

**Note :** All biopsy specimen will be stored for 15 (fifteen)days, block and slides for 5(five) years only from the time of receipt at the laboratory. No request ,for any of the above ,will be entertained after the due date.

#### Reference

- i) Rosai and Ackerman's Surgical Pathology.
- ii) Modern Surgical Pathology.



**Gulshan Yadav, MD**  
Consultant Pathologist