

Patient Name Ms. SAIMA E/O HALLAN
Age/Sex 24YRS/F
Patient ID 042003150133
Specimen ID MOLQ/B-654-20

Client Name A-One Collection Centre,
Jammu & Kashmir

Specimen Received 15-03-2020
Specimen Type Tissue
Collection Date 15-03-2020
Report Date 19-03-2020

SURGICAL PATHOLOGY REPORT

Lipoma (Site not mentioned)

DIAGNOSIS

LIPOMA

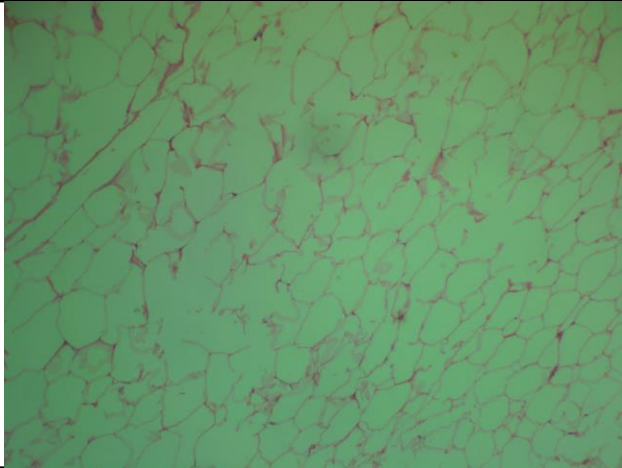

SPECIMEN

Lipoma (Site not mentioned)

GROSS

Received 3x2 cm yellowish tissue piece.

Microscopy

Section examined shows mature adipose cells with few inflammatory cells.

No granuloma seen. No malignant cells seen.

Note : All biopsy specimen will be stored for 15 (fifteen) days, block and slides for 5 (five) years only from the time of receipt at the laboratory. No request, for any of the above, will be entertained after the due date.

Reference

- i) Rosai and Ackerman's Surgical Pathology.
- ii) Modern Surgical Pathology.



Gulshan Yadav, MD
Consultant Pathologist