

<b>Patient Name</b>	Mr. MOHD IQBAL R/O CHAKPATH	<b>Client Name</b>	Apex Medicare, Jammu & Kashmir	<b>Specimen Received</b>	11-Feb-2020
<b>Age/Sex</b>	45 YRS/M			<b>Specimen Type</b>	Tissue
<b>Patient ID</b>	042003110179			<b>Collection Date</b>	11-Feb-2020
<b>Specimen ID</b>	MOLQ/B-603/2020			<b>Report Date</b>	16-Feb-2020

## SURGICAL PATHOLOGY REPORT

### Fistula

#### DIAGNOSIS

**NON SPECIFIC INFLAMMATION.**

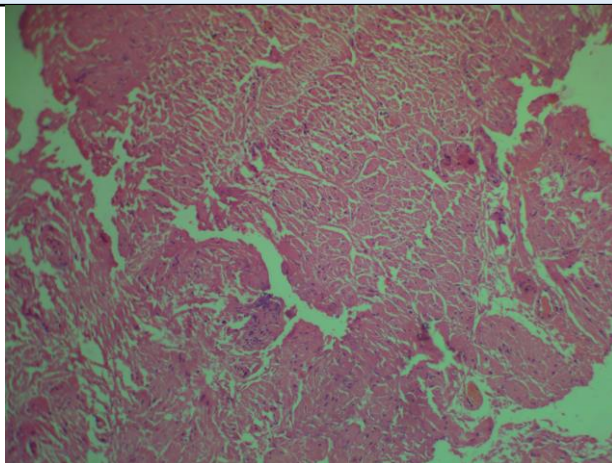

#### SPECIMEN

Fistula

#### GROSS

Received Two 2x2cm and 1x1cm grayish white tissue piece.

#### Microscopy

Section examined shows fibrocollagenous tissue, blood vessels and inflammatory cells.

No granuloma seen. No malignant cells seen.

**Note :** All biopsy specimen will be stored for 15 (fifteen)days, block and slides for 5(five) years only from the time of receipt at the laboratory. No request ,for any of the above ,will be entertained after the due date.

#### Reference

- i) Rosai and Ackerman's Surgical Pathology.
- ii) Modern Surgical Pathology.

**Gulshan Yadav, MD**  
Consultant Pathologist