

|                     |                             |                    |                                |                          |             |
|---------------------|-----------------------------|--------------------|--------------------------------|--------------------------|-------------|
| <b>Patient Name</b> | Ms. SHAZIA JAN R/O QAZIGUND | <b>Client Name</b> | Apex Medicare, Jammu & Kashmir | <b>Specimen Received</b> | 11-Feb-2020 |
| <b>Age/Sex</b>      | 27 YRS/F                    |                    |                                | <b>Specimen Type</b>     | Tissue      |
| <b>Patient ID</b>   | 042003110178                |                    |                                | <b>Collection Date</b>   | 11-Feb-2020 |
| <b>Specimen ID</b>  | MOLQ/B-602/2020             |                    |                                | <b>Report Date</b>       | 13-Feb-2020 |

## SURGICAL PATHOLOGY REPORT

### Right Breast Abscess

#### DIAGNOSIS

**BENIGN INFLAMMATORY LESION.**

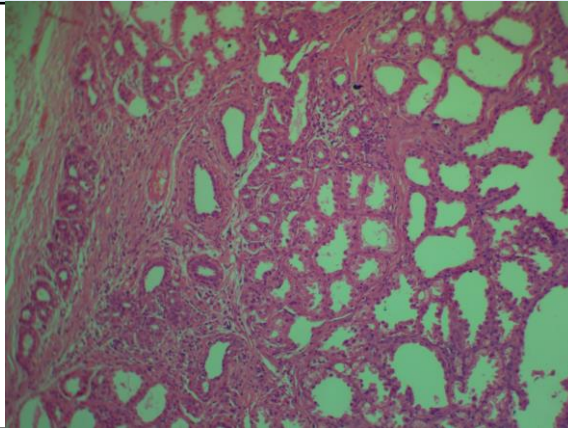

#### SPECIMEN

Right Breast Abscess

#### GROSS

Received 2x1 cm greyish white tissue piece.

#### Microscopy

Section examined shows large numbers of ducts with cuboidal epithelium with small round nucleus surrounded by fibro collagenous tissue and inflammatory cells

No granuloma seen. No malignant cells seen.

**Note :** All biopsy specimen will be stored for 15 (fifteen)days, block and slides for 5(five) years only from the time of receipt at the laboratory. No request ,for any of the above ,will be entertained after the due date.

#### Reference

- i) Rosai and Ackerman's Surgical Pathology.
- ii) Modern Surgical Pathology.

**Gulshan Yadav, MD  
Consultant Pathologist**