

Patient Name Mrs. NAGEENA
Age/Sex 40 YRS/F
Patient ID 012003130010
Specimen ID MOLQ/B-626-20

Client Name Mr. Mukesh Kumar, Agra

Specimen Received 13-03-2020
Specimen Type Tissue
Collection Date 13-03-2020
Report Date 16-03-2020

SURGICAL PATHOLOGY REPORT

Uterus with Cervix

DIAGNOSIS

CHRONIC CERVICITIS

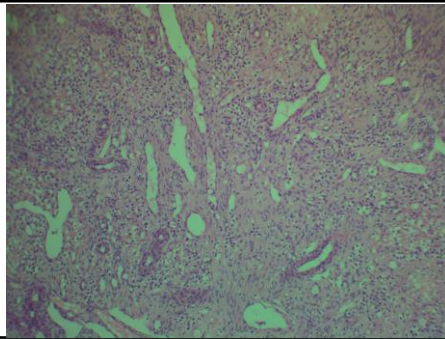

SPECIMEN

Uterus with Cervix

GROSS

Received 8x12 cm uterus with cervix with bilateral adnexa. Ovary size 3x2 cm, 3x2 cm.

Microscopy


Section examined shows

- 1) Endometrium with proliferative phase
- 2) Myometrium with superficial adenomyosis
- 3) Cervix with mononuclear inflammatory cells
- 4) Ovary and tube unremarkable
- 5) Other ovary and tube unremarkable

Note : All biopsy specimen will be stored for 15 (fifteen) days, block and slides for 5 (five) years only from the time of receipt at the laboratory. No request, for any of the above, will be entertained after the due date.

Reference

- i) Rosai and Ackerman's Surgical Pathology.
- ii) Modern Surgical Pathology.


Gulshan Yadav, MD
Consultant Pathologist