

<b>Patient Name</b>	Mrs. ASHMEENA	<b>Client Name</b>	Unique Lab, Tauru	<b>Specimen Received</b>	09/03/2020
<b>Age/Sex</b>	32YRS/F			<b>Specimen Type</b>	Tissue
<b>Patient ID</b>	012003090193			<b>Collection Date</b>	09/03/2020
<b>Specimen ID</b>	MOLQ/B-584-20			<b>Report Date</b>	13/03/2020

## SURGICAL PATHOLOGY REPORT

### Uterus with Cervix

#### DIAGNOSIS

**CHRONIC CERVICITIS**

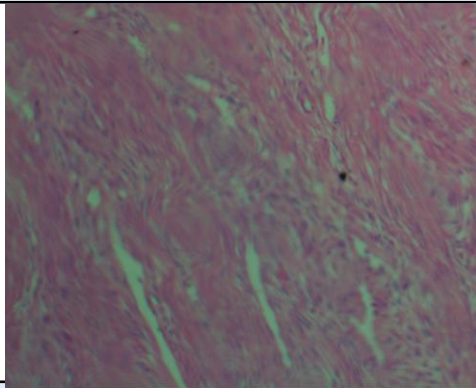

#### **SPECIMEN**

Uterus with Cervix

#### **GROSS**

Received 9x6 cm uterus with cervix with bilateral adnexa. Ovary size 3.8x3 cm (cut section shows multiloculated cyst with clear fluid), 4x2.5 cm (cut section shows multiloculated cyst with clear fluid).

#### **Microscopy**

Section examined shows

- 1) Endometrium with proliferative phase
- 2) Myometrium with muscle bundles
- 3) Cervix with mononuclear inflammatory cells and epidermidization
- 4) Ovary with Simple Cyst and tube unremarkable
- 5) Other ovary with Simple Cyst and tube unremarkable

**Note :** All biopsy specimen will be stored for 15 (fifteen) days, block and slides for 5 (five) years only from the time of receipt at the laboratory. No request ,for any of the above ,will be entertained after the due date.

#### **Reference**

- i) Rosai and Ackerman's Surgical Pathology.
- ii) Modern Surgical Pathology.

**Gulshan Yadav, MD**  
Consultant Pathologist