

Patient Name	Mrs. SUNITA	Client Name	Civil Hospital Sec-10	Specimen Received	06/03/2020
Age/Sex	40YRS/F			Specimen Type	Tissue
Patient ID	092003060018			Collection Date	06/03/2020
Specimen ID	MOLQ/B-557-20			Report Date	12/03/2020

SURGICAL PATHOLOGY REPORT

Uterus with Bilateral Adnexa

DIAGNOSIS

CHRONIC CERVICITIS.

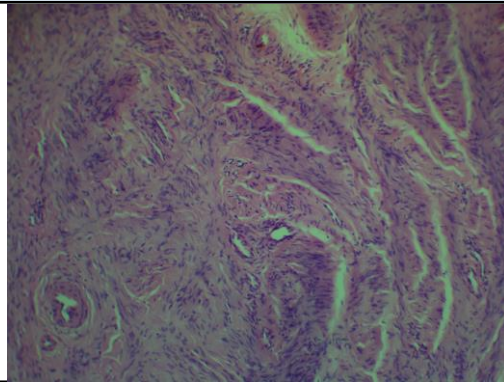

SPECIMEN

Uterus with Bilateral Adnexa

GROSS

Received 10x4.9 cm uterus with cervix with bilateral adnexa. Ovary size 3.5X2.1 cm, 2.1x2 cm.

Microscopy

Section examined shows

- 1)Endometrium with proliferative phase
- 2)Myometrium with muscle bundles
- 3)Cervix with mononuclear inflammatory cells
- 4)Ovary with Simple Cyst and Luteal Cyst and tube unremarkable
- 5)Other ovary and tube unremarkable

Note : All biopsy specimen will be stored for 15 (fifteen)days, block and slides for 5(five) years only from the time of receipt at the laboratory. No request ,for any of the above ,will be entertained after the due date.

Reference

- i) Rosai and Ackerman's Surgical Pathology.
- ii) Modern Surgical Pathology.

Gulshan Yadav, MD
Consultant Pathologist