

Patient Name	Mrs. KRISHNA 49842	Client Name	Pushpanjali Hospital (Rewari)	Specimen Received	07/03/2020
Age/Sex	65YRS/F			Specimen Type	Tissue
Patient ID	012003070025			Collection Date	07/03/2020
Specimen ID	MOLQ/B-549-20			Report Date	12/03/2020

SURGICAL PATHOLOGY REPORT

Right Lower Limb Varicose Vein

DIAGNOSIS

**VARICOSE VEIN
CONSENSUS WITH CLINICAL FINDINGS.**

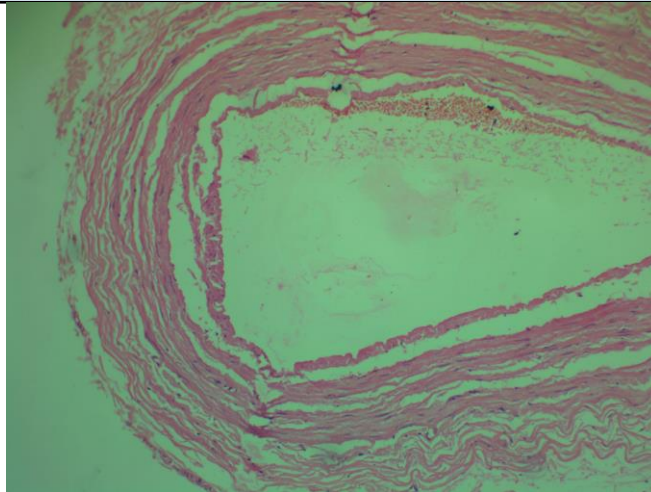

SPECIMEN

Right Lower Limb Varicose Vein

GROSS

Received 21x0.8 cm grayish white tissue piece.

Microscopy

Section examined shows dilated blood vessels lined by endothelial lined cells. Section also shows surrounding fibrocollagenous tissue and blood vessels.

No granuloma seen. No malignant cells seen.

Note : All biopsy specimen will be stored for 15 (fifteen)days, block and slides for 5(five) years only from the time of receipt at the laboratory. No request ,for any of the above ,will be entertained after the due date.

Reference

- i) Rosai and Ackerman's Surgical Pathology.
- ii) Modern Surgical Pathology.

**Gulshan Yadav, MD
Consultant Pathologist**