

**Patient Name** Ms. NELOFAR /PRANG  
**Age/Sex** 20YRS/F  
**Patient ID** 042002280103  
**Specimen ID** MOLQ/B-495/2020

**Client Name** Bandipora Collection Centre,  
Jammu & Kashmir

**Specimen Received** 28-02-2020  
**Specimen Type** Tissue  
**Collection Date** 28-02-2020  
**Report Date** 07-03-2020

## SURGICAL PATHOLOGY REPORT

### Anal Swelling

#### DIAGNOSIS

#### HEMORROIDS

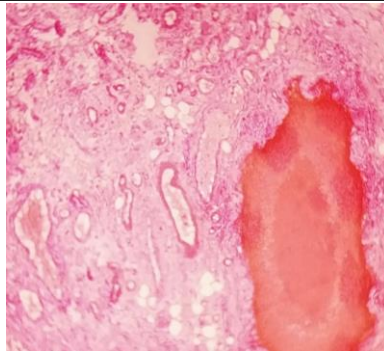

#### SPECIMEN

Anal Swelling

#### GROSS

Received 1x1 cm greyish white tissue piece.

#### Microscopy

Section examined shows submucosal glands, fibro collagenous tissue with blood vessels.  
No granuloma and no malignant cells seen.

**Note :** All biopsy specimen will be stored for 15 (fifteen)days, block and slides for 5(five) years only from the time of receipt at the laboratory. No request ,for any of the above ,will be entertained after the due date.

#### Reference

- i) Rosai and Ackerman's Surgical Pathology.
- ii) Modern Surgical Pathology.



**Gulshan Yadav, MD**  
**Consultant Pathologist**