

Patient Name	Ms. SHAGUFTA AKHTAR R/O PAHLOO	Client Name	Apex Medicare, Jammu & Kashmir	Specimen Received	28/02/2020
Age/Sex	28YRS/F			Specimen Type	Tissue
Patient ID	042002280008			Collection Date	28/02/2020
Specimen ID	MOLQ/B-489-20			Report Date	02/03/2020

SURGICAL PATHOLOGY REPORT

Lipoma on Buttock

DIAGNOSIS

FIBROLIPOMA

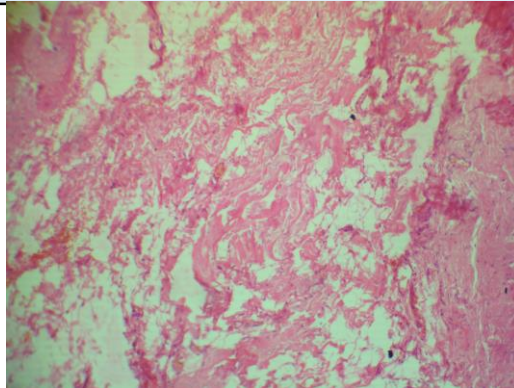

SPECIMEN

Lipoma on Buttock

GROSS

Received two yellowish tissue piece, 5x2 cm and 3x3 cm.

Microscopy

Section examined shows mature adipose cells, fibrocollagenous tissue.

No granuloma seen. No malignant cells seen.

Note : All biopsy specimen will be stored for 15 (fifteen) days, block and slides for 5 (five) years only from the time of receipt at the laboratory. No request, for any of the above, will be entertained after the due date.

Reference

- i) Rosai and Ackerman's Surgical Pathology.
- ii) Modern Surgical Pathology.


Gulshan Yadav, MD
Consultant Pathologist