

Patient Name	Mrs. KAVITA	Client Name	Shri Balaji Multispeciality Hospital-Gurgaon	Specimen Received	27/02/2020
Age/Sex	42YRS/F			Specimen Type	Tissue
Patient ID	012002270317			Collection Date	27/02/2020
Specimen ID	MOLQ/B-478-20			Report Date	02/03/2020

SURGICAL PATHOLOGY REPORT

Cyst of Right Forearm

DIAGNOSIS

BENIGN KERATIGENOUS CYST

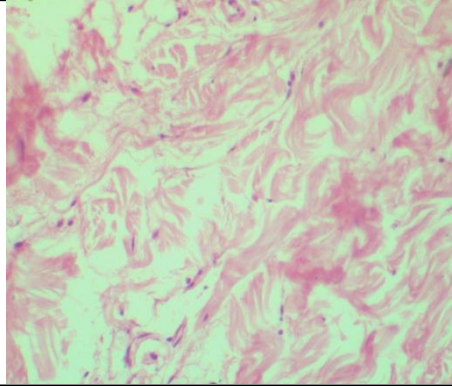

SPECIMEN

Cyst of Right Forearm

GROSS

Received 1x1 cm grayish white tissue piece. Cut section shows cheesy material.

Section examined shows squamous lining epithelium with keratin flakes and fibrocollagenous tissue.

No granuloma seen. No malignant cells seen.

Note : All biopsy specimen will be stored for 15 (fifteen)days, block and slides for 5(five) years only from the time of receipt at the laboratory. No request ,for any of the above ,will be entertained after the due date.

Reference

- Rosai and Ackerman's Surgical Pathology.
- Modern Surgical Pathology.


Gulshan Yadav, MD
Consultant Pathologist