

Patient Name	Mrs. SOMLATA W/O RAKESH	Client Name	Lalita Memorial Hospital Pvt. Ltd. (Rewari)	Specimen Received	27/02/2020
Age/Sex	45YRS/F			Specimen Type	Tissue
Patient ID	012002270312			Collection Date	27/02/2020
Specimen ID	MOLQ/B-476-20			Report Date	02/03/2020

SURGICAL PATHOLOGY REPORT

Uterus with Cervix

DIAGNOSIS

LEIOMYOMA

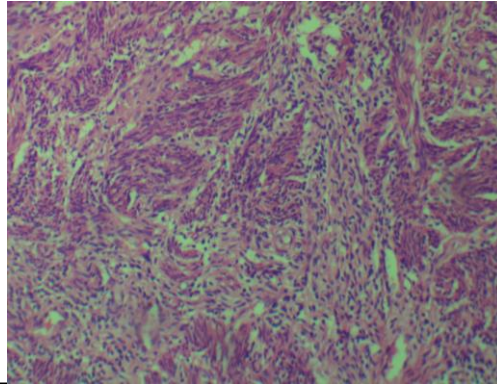

SPECIMEN

Uterus with Cervix

GROSS

Received 7x6 cm uterus with cervix with bilateral adnexa. Ovary size 2x2 cm, 2x1.5 cm. Cut section shows 1x1 cm fibroid.

Microscopy

Section examined shows

- 1) Endometrium with proliferative phase
- 2) Myometrium with muscle bundles
- 3) Cervix with mononuclear inflammatory cells
- 4) Ovary with simple cyst and tube unremarkable
- 5) Other ovary and tube unremarkable
- 6) Fibroid with interlacing muscle bundles

Note : All biopsy specimen will be stored for 15 (fifteen) days, block and slides for 5 (five) years only from the time of receipt at the laboratory. No request, for any of the above, will be entertained after the due date.

Reference

- i) Rosai and Ackerman's Surgical Pathology.
- ii) Modern Surgical Pathology.


Gulshan Yadav, MD
Consultant Pathologist