

Patient Name	Mr. BASHIR AHMAD R/O KHULL	Client Name	Apex Medicare, Jammu & Kashmir	Specimen Received	27/02/2020
Age/Sex	58YRS/M			Specimen Type	Tissue
Patient ID	012002260320			Collection Date	27/02/2020
Specimen ID	MOLQ/B-481-20			Report Date	02/03/2020

SURGICAL PATHOLOGY REPORT

Right inguinal hernia

DIAGNOSIS

NORMAL TESTIS WITH HERNIAL SAC.

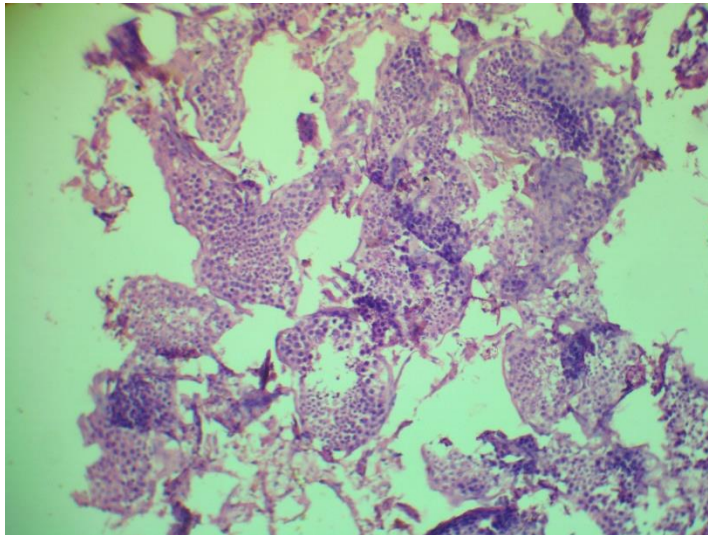

SPECIMEN

Right inguinal hernia

GROSS

Received 10x5 cm grayish white tissue piece. Cut section shows 3x3 cm testis.

Microscopy

Section examined shows seminiferous tubules with immature and mature spermatogenic cells surrounded by supporting cells and fibrocollagenous tissue.

Hernial Sac shows fibrocollagenous tissue, blood vessels.

No granuloma seen. No malignant cells seen.

Note : All biopsy specimen will be stored for 15 (fifteen) days, block and slides for 5 (five) years only from the time of receipt at the laboratory. No request, for any of the above, will be entertained after the due date.

Reference

- i) Rosai and Ackerman's Surgical Pathology.
- ii) Modern Surgical Pathology.

**Gulshan Yadav, MD
Consultant Pathologist**