

| | | | | | |
|---------------------|----------------|--------------------|-------------------------------------|--------------------------|------------|
| Patient Name | Mr. IKBAL KHAN | Client Name | Family Hospital and Surgical Centre | Specimen Received | 26/02/2020 |
| Age/Sex | 42YRS/M | | | Specimen Type | Tissue |
| Patient ID | 012002260222 | | | Collection Date | 26/02/2020 |
| Specimen ID | MOLQ/B-457-20 | | | Report Date | 02/03/2020 |

SURGICAL PATHOLOGY REPORT

? Lipoma Back

DIAGNOSIS

FIBROLIPOMA

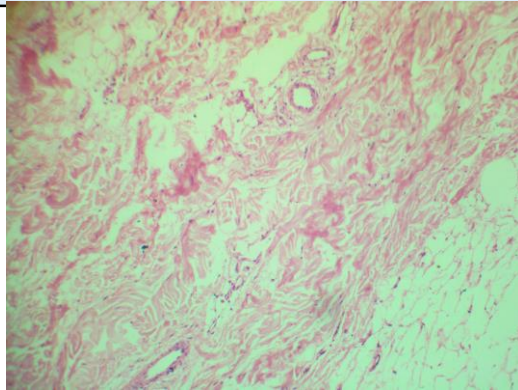

SPECIMEN

? Lipoma Back

GROSS

Received autolyzed 6.2x4cm greyish white tissue piece.

Microscopy

Section examined shows mature adipose cells with fibrocollagenous tissue and blood vessels. No granuloma seen. No malignant cells seen.

Note : All biopsy specimen will be stored for 15 (fifteen) days, block and slides for 5 (five) years only from the time of receipt at the laboratory. No request, for any of the above, will be entertained after the due date.

Reference

- i) Rosai and Ackerman's Surgical Pathology.
- ii) Modern Surgical Pathology.

Gulshan Yadav, MD
Consultant Pathologist