

Patient Name	Mr. M. AKBAR /RADWANI	Client Name	Apex Medicare, Jammu & Kashmir	Specimen Received	25/02/2020
Age/Sex	65YRS/M			Specimen Type	Tissue
Patient ID	012002250400			Collection Date	25/02/2020
Specimen ID	MOLQ/B-450-20			Report Date	28/02/2020

SURGICAL PATHOLOGY REPORT

Hemorrhoids

DIAGNOSIS

HEMORROIDS

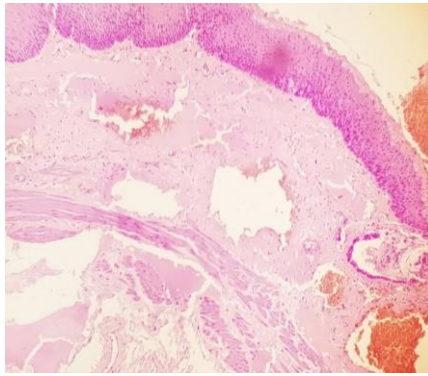

SPECIMEN

Hemorrhoids

GROSS

Received 1.5x1.3 cm and 1x1 cm greyish white tissue piece.

Microscopy

Section examined shows submucosal glands, fibro collagenous tissue with blood vessels. No granuloma and no malignant cells seen.

Note : All biopsy specimen will be stored for 15 (fifteen)days, block and slides for 5(five) years only from the time of receipt at the laboratory. No request ,for any of the above ,will be entertained after the due date.

Reference

- i) Rosai and Ackerman's Surgical Pathology.
- ii) Modern Surgical Pathology.

Gulshan Yadav, MD
Consultant Pathologist