

Patient Name Mr. MAHESH
Age/Sex 37YRS/M
Patient ID 012002250179
Specimen ID MOLQ/B-443-20

Client Name Shri Balaji Multispeciality
Hospital-Gurgaon

Specimen Received 25-Feb-2020
Specimen Type Tissue
Collection Date 25-Feb-2020
Report Date 28-Feb-2020

SURGICAL PATHOLOGY REPORT

Soft Tissue Swelling (Right Thigh)

DIAGNOSIS

BENIGN MESENCHYMAL LESION

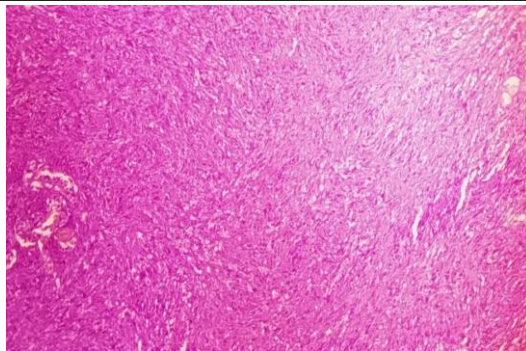

SPECIMEN

Soft Tissue Swelling (Right Thigh)

GROSS

Received 1.2x2.1 cm grayish white tissue piece.

Microscopy

Section examined shows cells arranged in fascicles with fibrocollagenous tissue with round to oval nucleus.

No granuloma seen. No malignant cells seen.

Note : All biopsy specimen will be stored for 15 (fifteen)days, block and slides for 5(five) years only from the time of receipt at the laboratory. No request ,for any of the above ,will be entertained after the due date.

Reference

- i) Rosai and Ackerman's Surgical Pathology.
- ii) Modern Surgical Pathology.



Gulshan Yadav, MD
Consultant Pathologist