

Patient Name Mrs. KARESHNI
Age/Sex 50YRS/F
Patient ID 012002230002
Specimen ID MOLQ/B-420-20

Client Name S. M. Diagnostics, Kaithal

Specimen Received 23-Feb-2020
Specimen Type Tissue
Collection Date 23-Feb-2020
Report Date 27-Feb-2020

SURGICAL PATHOLOGY REPORT

Uterus with Cervix

DIAGNOSIS

CHRONIC CERVICITIS

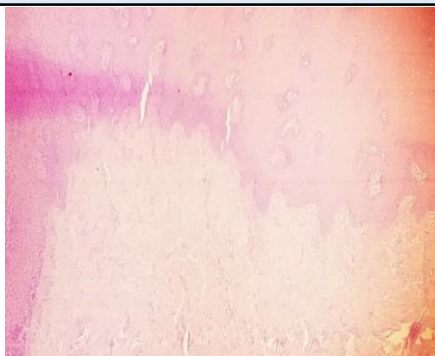

SPECIMEN

Uterus with Cervix

GROSS

Received 10x7 cm uterus with cervix with bilateral adnexa. Ovary size 2x2 cm, 2x2 cm.

Microscopy

Section examined shows

- 1) Endometrium with proliferative phase
- 2) Myometrium with muscle bundles
- 3) Cervix with mononuclear inflammatory cells
- 4) Ovary with luteal cyst and tube unremarkable
- 5) Other ovary with luteal cyst and simple cyst and tube unremarkable

Note : All biopsy specimen will be stored for 15 (fifteen) days, block and slides for 5 (five) years only from the time of receipt at the laboratory. No request, for any of the above, will be entertained after the due date.

Reference

- i) Rosai and Ackerman's Surgical Pathology.
- ii) Modern Surgical Pathology.



Gulshan Yadav, MD
Consultant Pathologist