

Patient Name Mr. AB RASHID
Age/Sex 50YRS/M
Patient ID 012002230273
Specimen ID MOLQ/B-429/2020

Client Name Faith Clinical Laboratory
Jammu & Kashmir

Specimen Received 23/02/2020
Specimen Type Tissue
Collection Date 23/02/2020
Report Date 27/02/2020

SURGICAL PATHOLOGY REPORT

Swelling Right Scapular region

DIAGNOSIS

LIPOMA.

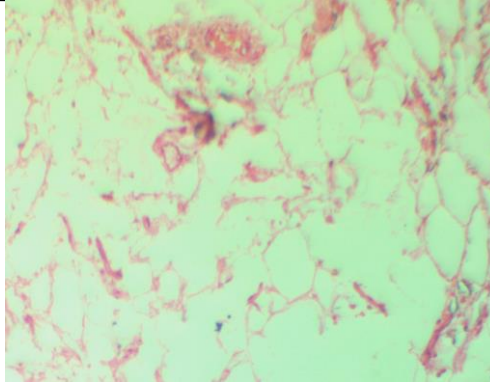

SPECIMEN

Swelling Right Scapular region

GROSS

Received 8x5.6cm yellowish tissue piece.

Microscopy

Section examined shows mature adipose cells with fibrocollagenous tissue.
No granuloma seen. No malignant cells seen.

Note : All biopsy specimen will be stored for 15 (fifteen)days, block and slides for 5(five) years only from the time of receipt at the laboratory. No request ,for any of the above ,will be entertained after the due date.

Reference

- i) Rosai and Ackerman's Surgical Pathology.
- ii) Modern Surgical Pathology.


Gulshan Yadav, MD
Consultant Pathologist