

Patient Name	Mrs. POOJA W/O RAKESH	Client Name	Path Star Diagnostic	Specimen Received	18/02/2020
Age/Sex	29YRS/F			Specimen Type	Tissue
Patient ID	012002180304			Collection Date	18/02/2020
Specimen ID	MOLQ/B-367/2020			Report Date	22/02/2020

SURGICAL PATHOLOGY REPORT

Right Fallopian Tube

DIAGNOSIS

RIGHT TUBE CONFIRMED AND UNREMARKABLE.

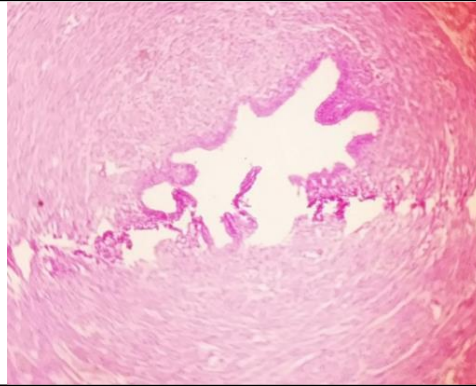

SPECIMEN

Right Fallopian Tube

GROSS

Received 1x0.5cm tubular tissue piece.

Microscopy

Tube confirmed and unremarkable.

Note : All biopsy specimen will be stored for 15 (fifteen) days, block and slides for 5 (five) years only from the time of receipt at the laboratory. No request ,for any of the above ,will be entertained after the due date.

Reference

- i) Rosai and Ackerman's Surgical Pathology.
- ii) Modern Surgical Pathology.

Gulshan Yadav, MD
Consultant Pathologist