Patient Name Mrs. POOJA W/O RAKESH Client Name Path Star Diagnostic

 Age/Sex
 29YRS/F

 Patient ID
 012002180304

 Specimen ID
 MOLQ/B-367/2020

 Specimen Received
 18/02/2020

 Specimen Type
 Tissue

 Collection Date
 18/02/2020

 Report Date
 22/02/2020

SURGICAL PATHOLOGY REPORT

Right Fallopian Tube

DIAGNOSIS

RIGHT TUBE CONFIRMED AND UNREMARKABLE.

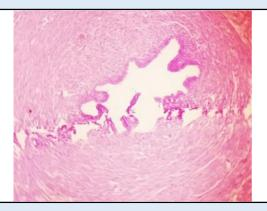

SPECIMEN

Right Fallopian Tube

GROSS

Received 1x0.5cm tubular tissue piece.

Microscopy

Tube confirmed and unremarkable.

Note: All biopsy specimen will be stored for 15 (fifteen)days, block and slides for 5(five) years only from the time of receipt at the laboratory. No request ,for any of the above ,will be entertained after the due date.

Reference

- i) Rosai and Ackerman's Surgical Pathology.
- ii) Modern Surgical Pathology.

Gulshan Yadav, MD Consultant Pathologist

Report generated at MolQ Laboratory, Gurgaon