

Patient Name Mrs. SOMARANI DAS
Age/Sex 28YRS/F
Patient ID 012002220194
Specimen ID MOLQ/B-413/2020

Client Name Ektaa Hospital

Specimen Received 22/02/2020
Specimen Type Tissue
Collection Date 22/02/2020
Report Date 25/02/2020

SURGICAL PATHOLOGY REPORT

Perianal Fistula

DIAGNOSIS

CHRONIC NON SPECIFIC INFLAMMATION

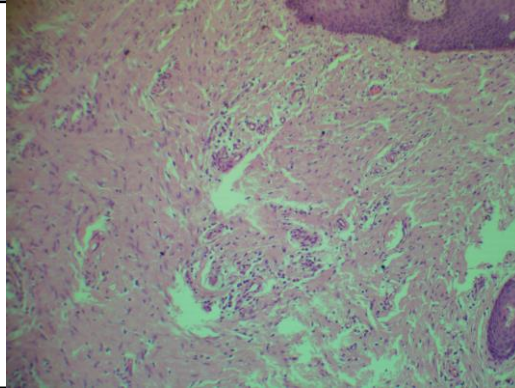

SPECIMEN

Perianal Fistula

GROSS

Received 2.3x1.9cm grayish white tissue piece.

Microscopy

Section examined shows squamous lining epithelium with round to oval nucleus with fibrocollageneous tissue and inflammatory cell.

No granuloma seen. No malignant cells seen.

Note : All biopsy specimen will be stored for 15 (fifteen)days, block and slides for 5(five) years only from the time of receipt at the laboratory. No request ,for any of the above ,will be entertained after the due date.

Reference

- i) Rosai and Ackerman's Surgical Pathology.
- ii) Modern Surgical Pathology.


Gulshan Yadav, MD
Consultant Pathologist