

Patient Name	Mrs. RAJ BALA	Client Name	Family Hospital and Surgical Centre	Specimen Received	20/02/2020
Age/Sex	32YRS/F			Specimen Type	Tissue
Patient ID	012002200192			Collection Date	20/02/2020
Specimen ID	MOLQ/B-394-20			Report Date	25/02/2020

SURGICAL PATHOLOGY REPORT

Right Tonsillar Growth

DIAGNOSIS

MILD INFLAMMATORY LESION.

KINDLY, CO-RELATE WITH CLINICAL FINDINGS.

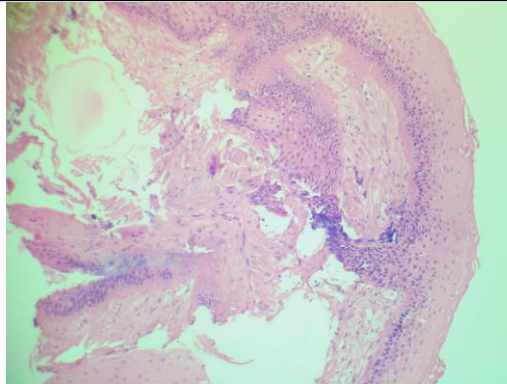

SPECIMEN

Right Tonsillar Growth

GROSS

Received tiny multiple greyish white tissue piece.

Microscopy

Section examined shows squamous lining epithelium with flat interface. Deeper tissue shows fibrocollagenous tissue, blood vessels, inflammatory cells. Presence of fibrin intermixed with inflammatory cells are also evident.

No granuloma seen. No malignant cells seen.

Note : All biopsy specimen will be stored for 15 (fifteen) days, block and slides for 5 (five) years only from the time of receipt at the laboratory. No request, for any of the above, will be entertained after the due date.

Reference

- i) Rosai and Ackerman's Surgical Pathology.
- ii) Modern Surgical Pathology.

**Gulshan Yadav, MD
Consultant Pathologist**