

**Patient Name** Mrs. MANJU  
**Age/Sex** 30YRS/F  
**Patient ID** 012002210051  
**Specimen ID** MOLQ/B-402/2020

**Client Name** Kriti Hospital

**Specimen Received** 21/02/2020  
**Specimen Type** Tissue  
**Collection Date** 21/02/2020  
**Report Date** 24/02/2020

## SURGICAL PATHOLOGY REPORT

### Tubal Ligation

#### DIAGNOSIS

**BILATERAL TUBES CONFIRMED AND UNREMARKABLE.**

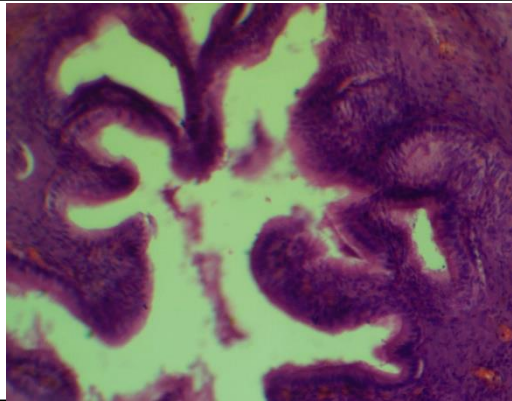

#### SPECIMEN

Tubal Ligation

#### GROSS

Received 1x0.5cm each two grayish white tissue piece in a single container.

#### Microscopy

Bilateral tubes confirmed and unremarkable

**Note :** All biopsy specimen will be stored for 15 (fifteen) days, block and slides for 5 (five) years only from the time of receipt at the laboratory. No request ,for any of the above ,will be entertained after the due date.

#### Reference

- i) Rosai and Ackerman's Surgical Pathology.
- ii) Modern Surgical Pathology.

  
**Gulshan Yadav, MD**  
Consultant Pathologist