

Patient Name Ms. KANIKA
Age/Sex 28YRS/F
Patient ID 012002210006
Specimen ID MOLQ/B-401/2020

Client Name IRCC Hospital, Panchkula

Specimen Received 21/02/2020
Specimen Type Tissue
Collection Date 21/02/2020
Report Date 24/02/2020

SURGICAL PATHOLOGY REPORT

Ectopic Pregnancy

DIAGNOSIS

TUBAL ECTOPIC PREGNANCY.

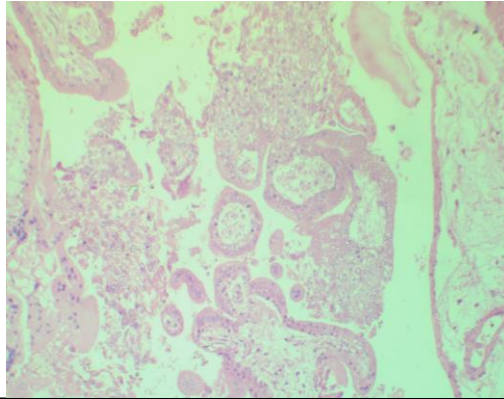

SPECIMEN

Ectopic Pregnancy

GROSS

Received Two 2.3x2.6cm and 0.5x0.5cm grayish white tissue piece. Cut section shows blood clot.

Microscopy

1. Section examined shows trophoblastic cells with blood clot.
2. No granuloma seen. No malignant cells seen.

Note : All biopsy specimen will be stored for 15 (fifteen) days, block and slides for 5 (five) years only from the time of receipt at the laboratory. No request, for any of the above, will be entertained after the due date.

Reference

- i) Rosai and Ackerman's Surgical Pathology.
- ii) Modern Surgical Pathology.


Gulshan Yadav, MD
Consultant Pathologist