

**Patient Name** Ms. AMITA DAGER  
**Age/Sex** 39YRS/F  
**Patient ID** 012002190292  
**Specimen ID** MOLQ/B-390-20

**Client Name** Goyal Nursing Home, Palwal

**Specimen Received** 19-Feb-2020  
**Specimen Type** Tissue  
**Collection Date** 19-Feb-2020  
**Report Date** 23-Feb-2020

## SURGICAL PATHOLOGY REPORT

# Abdominal Hystrectomy with Bilateral Salpinxgectomy

### DIAGNOSIS

### LEIOMYOMA



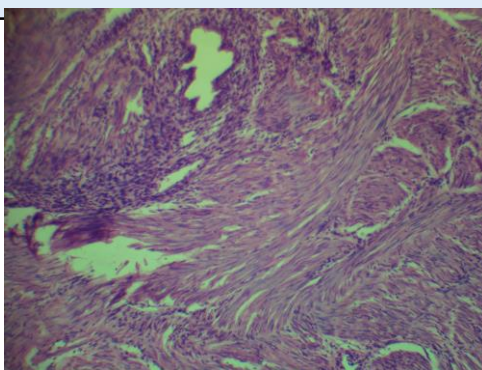

### SPECIMEN

Abdominal Hystrectomy with Bilateral Salpinxgectomy

### GROSS

Received 9x6 cm uterus with cervix. Cut section shows 3.5x3 cm fibroid. No tubes received.

### Microscopy

Section examined shows

- 1) Endometrium with proliferative phase
- 2) Myometrium with adenomyosis
- 3) Cervix with mononuclear inflammatory cells
- 4) Fibroid with interlacing muscle bundles.

**Note :** All biopsy specimen will be stored for 15 (fifteen) days, block and slides for 5 (five) years only from the time of receipt at the laboratory. No request ,for any of the above ,will be entertained after the due date.

### Reference

- i) Rosai and Ackerman's Surgical Pathology.
- ii) Modern Surgical Pathology.



**Gulshan Yadav, MD**  
Consultant Pathologist